· Original article ·

Long-term success of Ahmed glaucoma valve in refractory glaucoma

Mahmut Kaya, Zeynep Ozbek, Aylın Yaman, Ismet Durak

Department of Ophthalmology, Dokuz Eylul University, Izmir, Turkey

Correspondence to: Zeynep Ozbek. Department of Ophthalmology, Dokuz Eylul University, Izmir, Turkey. zeynep. ozbek@ deu. edu. tr

Received: 2011-08-10 Accepted: 2011-12-20

Abstract

- AIM: To evaluate the long-term results and complications of Ahmed glaucoma valve (AGV) implantation in refractory glaucoma.
- METHODS: A retrospective review of 13 patients (13 eyes) with refractory glaucoma who underwent AGV implantation and had a minimum follow-up of 18 months was performed. All patients underwent a complete ophthalmologic examination and intraocular pressure (IOP) measurement before surgery and at 1 month, 3 months, 6 months, 1 year after surgery and yearly afterwards. Complications and the number of antiglaucoma medications needed were recorded.
- RESULTS: Mean age was 27. 3 ± 16.0 years. All eyes (100%) had at least one prior incisional surgery. Mean follow-up was 61. 3 ± 30.8 months. IOP was reduced from a mean of 35.0 ± 7.0 mmHg to 18.2 ± 7.9 mmHg at 12 months and to 17.0 ± 4.1 mmHg at 96 months (P<0.05) with a lower number of medications from baseline, 76. 9% patients required additional procedures to achieve the success criteria set by previously published series. The most common complications were encapculated cyst formation in eight eyes (61.5%) and tube exposure in four eyes (30.8%).
- CONCLUSION: Encapsulated cyst formation was the most common complication which hindered succesful IOP control after AGV implant insertion for refractory glaucoma. Despite cyst excision with anti-fibrotic agents, successful IOP reduction was not achieved in 76.9% of the patients without antiglaucoma medication.
- KEYWORDS: Ahmed glaucoma valve; encapsulated cyst; intraocular pressure; refractory glaucoma DOI;10.3969/j.issn.1672-5123.2012.07.01

Citation: Kaya M, Ozbek Z, Yaman A, Durak I. Long-term success of ahmed glaucoma valve in refractory glaucoma. *Guoji Yanke Zazhi (Int Eye Sci)* 2012;12(7):1221-1225

INTRODUCTION

V arious surgical approaches have been proposed for refractory glaucomas such as trabeculectomy with

adjunctive anti-fibrotic agents, cyclodestructive procedures, and glaucoma drainage devices [1]. Glaucoma drainage devices drain aqueous humor from the anterior chamber through a tube into a bleb overlying its plate that is located at the equatorial subconjunctival space. The aqueous filters through the bleb and is reabsorbed into the ocular and systemic circulation^[2,3]. Different kinds of glaucoma drainage devices have been used for three decades as an alternative to standard perilimbal filtering surgery or cyclodestructive procedures in refractory glaucoma^[4-6]. Indications include eyes with refractory glaucoma, such as neovascular glaucoma, uveitic glaucoma, glaucoma in aphakia and pseudophakia, glaucoma associated with trauma, vitreoretinal disorders, penetrating keratoplasty and eyes that have failed previous filtration surgery^[7,8]. In refractory glaucomas, prior glaucoma surgery seems to increase the risk of failure of Ahmed glaucoma valve (AGV) implantation by more than three-fold^[1,7]. The reported success rates with AGV implants are between 60% and 82% at 2 years [1-4], and 49% at five years of follow-up [1], with an 10% per year failure rate. However, long-term follow-up data are limited.

A number of complications involving the tube have been reported following insertion; such as tube blockage, retraction, exposure, malposition as well as more serious complications like hypotony, choroidal effusion, choroidal hemorrage, cataract, retinal detachment and diplopia^[7,9].

The purpose of this study was to evaluate the long-term efficacy and safety of AGV implantation in complicated glaucomas.

MATERIALS AND METHODS

Materials A retrospective chart review of patients who underwent implantation of AGV at the Department of Ophthalmology, Dokuz Eylül University, between January 2001 and January 2008 was performed. Patients who underwent AGV implantation for refractory glaucoma were evaluated and 20 eyes of 20 patients with a follow-up longer than 18 months were included. Seven patients were excluded due to irregular follow-up. Inclusion criteria were elevated intraocular pressure (IOP) not responsive to conventional medical and surgical therapy or significant conjunctival scarring or inflammation precluding trabeculectomy.

Demographic data, included age, sex and preoperative data such as age at the time of the surgery, eye laterality, glaucoma diagnosis, prior ocular surgery, history of intraocular surgeries and laser procedures, best-corrected Snellen visual acuity (BCVA), IOP, antiglaucoma

medications and type of implants. Major postoperative complications were noted and the occurrence of encapsulated cysts and their management were assessed.

Postoperative data included BCVA, IOP levels, number of medications used, surgical complications, additional surgeries performed, and duration of follow-up. Preoperative and postoperative IOPs were measured by Goldmann applanation tonometry when applicable and/or Tono-Pen in eyes using Goldmann tonometry was not possible. Success was defined as IOP lower than 21mmHg and higher than 5mmHg and at least 30% of IOP reduction with or without glaucoma medications, without additional glaucoma surgery, and a visual acuity (VA) of hand motion at least.

Methods The surgical procedure consisted of an 1-stage polypropylene AGV (models S-2 or S-3 according to the age of the patient) implantation using a standardized surgical technique by three surgeons. After administration of regional or general anesthesia, a fornix-based conjunctival flap was fashioned in the superotemporal quadrant. After the excision of redundant Tenon's, a large Weck-cell sponge soaked in a 0.4mg/mL solution of MMC was placed on the episclera, under the conjunctiva and Tenon's capsule at the site where the implant plate was to be placed, for a contact time of 5 minutes. The application of the sponge was followed by irrigation with 30mL of balanced salt solution (BSS). The anterior edge of the plate was then secured with 9-0 nylon sutures to the sclera at least 8 mm away from the limbus. The tube tip was cut obliquely to protect the tube lumen from the iris. A 23-gauge needle tract was used to enter the anterior chamber through the limbus. The tube in the anterior chamber was positioned anterior to the iris and away from the corneal endothelium. Viscoelastic was injected to maintain the anterior chamber before tube insertion. The conjunctiva and Tenon capsule were reapproximated to the limbus with 8-0 polyglactin sutures (Vicryl; Ethicon, Inc, Somerville, New Jersey, USA).

During follow-up, antiglaucoma medications were introduced when the IOP was higher than 21 mmHg. For the purpose of comparing our results with previously published series, we defined successful IOP control as an IOP between 5 mmHg and 21 mmHg and a minimum of 30% IOP reduction. Eyes requiring further glaucoma surgery (including needling, encapsulated cyst excision, cyclophotocoagulation or removal of the implant) or eyes which lost light perception were classified as failures.

The postoperative regimen included topical antibiotics, cycloplegics and steroids for approximately 1 month. Antiglaucoma medication was added when required to improve IOP reduction. Patients were examined the next day and 1 week, 2 weeks, 1 month, 3, 6 months, 1 year, 2, 3, 4, 6 and 8 years after surgery.

Statistical Analysis Statistical analysis of preoperative and postoperative data were performed using Wilcoxon test for two-related samples. Differences with P values < 0. 05 were considered statistically significant.

Table 1 Patient demographics

No. of eyes (patients)	%
13	100
8	61
5	39
7	54
6	56
8	62
2	15
2	15
1	8
5	39
2	15
4	30
2	15
1	8
	13 8 5 7 6 8 2 2 1 5 2 4 2

RESULTS

Thirteen patients (13 eyes) were included in the study. Eleven eyes received model S-2 and two eyes received model S-3 AGV implants. Patient demographics were summarized in Table 1. The mean age was 27.3 ± 16.0 years (range: 13-71 years). Mean preoperative IOP was 35.0 ± 7.0 mmHg (range: 26-45mmHg).

All eyes had at least one prior intraocular surgery. Six of them (46.2%) had at least one prior glaucoma surgery before insertion of the AGV. Mean number of total previous surgeries was 1. 4 ± 0 . 8 (range: 1-4). Mean number of previous glaucoma surgeries was 1.8±1.1 (range: 1-4). Seven eyes (53.8%) had no prior glaucoma surgery. Of these 7 eyes, two eyes (15.4%) were aphakic, and two eyes (15.4%) had pars plana vitrectomy, one eye (7.7%) had prior penetrating keratoplasty and one eye (7.7%) had corneal repair and anterior segment reconstruction surgery. patients were followed for 61.3 ± 30.8 months (range: 18-96 months). There were twelve patients at 18 months, and eight patients at 96 months of follow-up. Mean number of preoperative antiglaucoma medication was 2.9 ± 0.9 (1-4). Before surgery, mean IOP was 35.2mmHg (±7.4mmHg) with an average of 2.9 (± 0.9) antiglaucoma medications. The postoperative mean IOP was 18.2 mmHg at 12 months with a mean of 1.8 (± 0.9) medications. Mean IOP was 17. 0mmHg (± 4.1 mmHg) with 2. 2 (± 0.5) medications at 96 months after AGV implantation (P < 0.05, Wilcoxon test). Figure 1 displays the course of mean IOP during the study.

All patients had complicated glaucoma and/or multiple surgeries before surgery, and in 46.1% of eyes, IOPs could be controlled with at least one antiglaucoma medication at the first month after surgery. Beta-blockers were the first choice

and followed by combination antiglaucomatous therapy thereafter.

The average $(\pm SD)$ number of antiglaucoma medications decreased from 2.8 (± 0.9) medications at baseline to 1.3 (± 0.5) at first month, 1.8 (± 1.3) at three months, 1.8 $(\pm$ 0.7) at six months, however none of the decreases were stastically significant (P>0.05, Wilcoxon test). Also, the average (±SD) number of antiglaucoma medications at first, second, third, fourth, sixth and eighth year were similar to baseline average (P>0.05, Wilcoxon test). Figure 2 displays the change in the number of medications during the study. Complications were observed in 10 eyes of 13 patients (76.9%). Four eyes (30.8%) had more than one complication. The most common complications were encapculated cyst formation in eight eyes (61.5%) and tube exposure in four eyes (30.8%) (Figure 3). Three eyes (23.1%) developed encapsulated blebs despite 5-fluorouracil (5-FU) injections with needling. The mean time from surgery to encapsulation was 8.2±2.7 months (range:5-14 months). Three eyes (23. 1%) underwent more than one encapsulated cyst excision. They subsequently had additional surgeries due to recurrent encapsulation with high IOP (two eyes underwent second AGV implantation (Figure 4) and two eyes underwent contact diode laser (transscleral cyclophotocoagulation). Recurrent encapsulation ocurred at a mean of 20.1 ± 6.9 months after excision (range: 11-30 months). Three eyes (23%) with corneal grafts experienced graft failure during the follow-up and underwent repeat keratoplasty. Transient hypotony, defined as an IOP less than 5mmHg, occurred in two eyes (15.4%). Mild to moderate anterior chamber hyphema was seen in two eyes (15.4%). Bullous choroidal detachment occurred in one eye (7.7%), in the early postoperative period, and resolved spontaneously.

Visual acuity remained stable in most of the eyes during follow-up. Mean visual acuity at baseline was $1.33~(\pm 0.57)$ logMAR units and at the last follow-up was $1.34~(\pm 0.60)$ logMAR units (P=1.00, Wilcoxon test).

DISCUSSION

AGV is a shunt device with a restriction flow mechanism that is used in refractory glaucoma either as a primary surgical option or after failure of conventional filtration procedures. The overall success rate varies among different types of glaucomas, ranging from 63 % to 100 % at one year of follow-up in different case series with different success criteria and various lengths of follow-up^[1]. The major cause of failure was excessive fibrosis and encapsulated cyst formation which were consistent with the other studies [9,10]. The incidence of bleb encapsulation has been estimated to be between 40% and 80% with the AGV implantation depending on the severity of glaucoma and number of prior surgeries [6,8]. Encapculated cyst formation was seen in 62% of patients in our study which is in accordance with literaure. Numerous surgical procedures including different types of implants with various sizes and materials with or without anti-fibrotic agents like MMC have been utilized in order to decrease the risk of encapsulated cyst

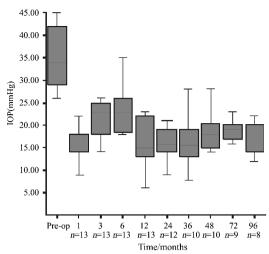

Figure 1 Graph showing the mean $IOP (mmHg \pm Standard deviation)$ before surgery and during follow-up.

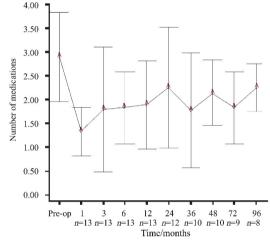

Figure 2 Graph showing the mean number of medications (± standard deviation) before surgery and during follow-up.

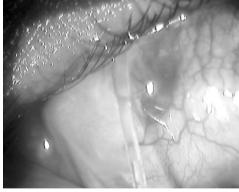

Figure 3 Photograph depicting tube exposure.



Figure 4 Picture of a patient with congenital glaucoma with two valve implants.

formation. Three eyes of our patients developed encapsulated blebs despite 5-fluorouracil (5-FU) injections with needling. Cyst excision and MMC application, needling and 5-FU injection, implantation of a second drainage device and contact diode laser cyclophotocuagulation are other surgical options in the management of encapsulated cysts and failure following AGV^[2,4,10-11]. Two eyes in our group underwent second AGV implantation and two eyes underwent contact diode laser (transscleral cyclophotocoagulation).

In our study, the AGV implant was able to decrease the mean (SD) preoperative IOP from 35.0(± 7.0) mmHg to 18.2(± 7.9) mmHg at 12 months and 17.0(± 4.1) mmHg at 96 months postoperatively. Long-term IOP control was provided with additional drug combinations. Because, all eyes had at least one prior intraocular surgery. Six of them (46.2%) had at least one prior glaucoma surgery before insertion of the AGV. One of the possible reasons is that we have a much higher percentage of cases who had secondary glaucoma (intraocular surgery, travmatic glaucoma, alcali burn). Secondary glaucoma was the most common preoperative diagnosis (62%) in our study.

Implant endplate size and its biomaterial have been considered to play a role in the final effect of glaucoma drainage devices on IOP control. Brasil et al [2] demonstrated similar efficacy between silicon (model FP-7) and polypropylene (model S-2) AGVs in controlling IOP in patients with refractory glaucoma. Ishida et al [11] showed probabilities of success of 94.2% at 12 months and 82.4% at 24 months for the silicone plate group and 83.2% at 12 months and 56.7% at 24 months for the polypropylene plate group. Tenon's cysts that required needling or surgical excision were observed in 4.5% underwent silicone device implantation and in 18.2% that underwent the polypropylene AGV implantation. Unfortunately we were unable to obtain silicone AGV implants at the time of the current study. The poyproylene material may be another reason for the high risk of our failures. Lai et al [12] reported that 16 of 65 eyes (24.6%) undergoing AGV implantation developed an encapsulated cyst as a postoperative complication. Overall, the cumulative probability of success with the AGV implant was 38.5% at mean 48 months of follow-up. In 2007. Souza et al [1] reported that approximately 50% of single-plate AGV implantations in refractory glaucoma were successful after five years of follow-up. Bayraktar et al [13] reported complete or partial success in 21 of the 25 eyes (84%) at the end of mean 8.5 months follow-up.

Capsule excision after failed Molteno surgery was examined by Valimaki $et~al~^{[10]}$. They reported a 52% success rate with revision alone (intraocular pressure less than 22mmHg), whereas 42% required a second tube shunt for intraocular pressure control. Smith $et~al~^{[14]}$ defined complete or partial success in sixteen of the 19 patients (84.2%) that were undergone second AGV surgeries, in all but two of these cases, topical antiglaucoma medication was necessary, and three patients were considered complete failures at 12 months and final follow-up. The mean drop in IOP at 12 months and

final follow-up was 8 mmHg (43%) and 7.9 mmHg (42%), respectively. The mean number of glaucoma medications used postoperatively (2.4 at 12 months and 2.6 at final follow-up) was significantly less than preoperatively (4.1).

In a multicentre, prospective, non-masked, paralel comparative study reported by Susana $^{[4]}$, 92 eyes with neovascular glaucoma were included. After randomisation, 45 eyes (48.9%) were given Ahmed valve insertion with partial intraoperative Tenon's capsule resection (PTRC) with adjunctive MMC and 47 eyes (51.1%) without PTRC. The success rate at the 1 year follow-up in PTRC eyes was 70.4% and for non-PTRC eyes 77.7%, both with and without any additional medication for lowering IOP. There was no statistical difference between the two group.

We performed partial intraoperative encapsulated cysts resection in eight eyes, and additional tube placement in two eyes. Three eyes underwent more than one encapsulated cyst excision. Total excision of the thick fibrous capsule and closure of the overlying conjunctiva was challenging due to excessive scarring and the fibrous capsule often reformed. Additional tube shunts can be placed in areas without prior surgical procedures. Our study, consistent with the study of Shah et al^[6], showed that placing an additional tube shunt was more effective than revision in controlling IOP. Corneal decompensation after AGV implant occured in two eyes with previous penetrating keratoplasty in our study and due to tube-corneal touch from anterior tube migration in one eye of our patients. Also occasional corneal touch due to pressure on the eve-ball at different times of the day such as during sleep is one of the postulated reasons about corneal decompensation i. e. eyes with tube implants.

In failures after AGV implantation cyclocryotherapy and contact diode laser cyclophotocuagulation are considered as a last resort option despite serious risks. In our study, two eyes underwent contact diode laser(transscleral cyclophotocoagulation). No major complication was observed in any of our patients after contact diode laser. Cyclocryotherapy as a means of ciliary body ablation to lower intraocular pressure has had variable success rates ranging from 29% to 76% and is associated with a high incidence of vision loss and phthisis bulbi^[15-17]. Contact diode laser cyclophotocuagulation has success rates ranging from 52% to 66% ^[18,19].

In the current study, 62% of the patients developed encapsulated cysts. Our management methodology consisted of needling and 5-FU injection first; followed by cyst excision and MMC application and finally second device implantation in two eyes. Three eyes underwent more than one encapsulated cyst excision+MMC. Successful IOP reduction was still not achieved in 77% without antiglaucoma medication. The low success rate in our study could be attributed to the fact that all patients had undergone at least one prior incisional surgery and hence had tendency for excessive scarring. Also small sample size is a major limitation of our study making it difficult to compare with other published reports. However high incidence of encapsulated

cysts and their tendency to recur despite the use of antifibrotic agents besides complications like tube exposure due to shortage of overlying conjunctiva have in time caused us to perform AGV implantation less and prefer diode laser surgery in refractory glaucoma.

In conclusion, refractory glaucoma is an extremely difficult situation to manage. Even with the variety of tube shunts available today, encapsulated cysts occur in 40%-80%. Valve type, material, plate size do not seem to have much effect on failure rates even with additional procedures like cyst excision and anti-fibrotic agents.

REFERENCES

- 1 Souza C, Tran DH, Loman J, Law SK, Coleman AL, Caprioli J. Long-term outcomes of Ahmed glaucoma valve implantation in refractory glaucomas. *Am J Ophthalmol* 2007;144(6):893-900
- 2 Brasil MV, Rockwood EJ, Smith SD. Comparison of silicone and polypropylene Ahmed Glaucoma Valve implants. *J Glaucoma* 2007; 16 (1):36-41
- 3 Syed HM, Law SK, Nam SH, Li G, Caprioli J, Coleman A. Baerveldt-350 implant versus Ahmed valve for refractory glaucoma: a case-controlled comparison. *J Glaucoma* 2004;13(1):38-45
- 4 Susanna R Jr. Latin American Glaucoma Society Investigators. Partial Tenon's capsule resection with adjunctive mitomycin C in Ahmed glaucoma valve implant surgery. *Br J Ophthalmol* 2003;87(8);994-998
- 5 Burgoyne JK, WuDunn D, Lakhani V, Cantor LB. Outcomes of sequential tube shunts in complicated glaucoma. *Ophthalmology* 2000; 107(2):309-314
- 6 Shah AA, WuDunn D, Cantor LB. Shunt revision versus additional tube shunt implantation after failed tube shunt surgery in refractory glaucoma. *Am J Ophthalmol* 2000;129(4):455-460
- 7 Assaad MH, Baerveldt G, Rockwood EJ. Glaucoma drainage devices: pros and cons. *Curr Opin Ophthalmol* 1999;10(2):147-153
- 8 Schwartz KS, Lee RK, Gedde SJ. Glaucoma drainage implants: a critical comparison of types. Curr Opin Ophthalmol 2006;17(2):181-189
- 9 Eibschitz-Tsimhoni M, Schertzer RM, Musch DC, Moroi SE. Incidence and management of encapsulated cysts following Ahmed glaucoma valve insertion. *J Glaucoma* 2005;14(4):276-279
- 10 Valimaki J, Tuulonen A, Airaksinen PJ. Capsule excision after failed Molteno surgery. *Ophthalmic Surg Lasers* 1997;28(5);382-386
- 11 Ishida K, Netland PA, Costa VP, Shiroma L, Khan B, Ahmed II. Comparison of polypropylene and silicone Ahmed Glaucoma Valves. *Ophthalmology* 2006;113(8):1320-1326
- 12 Lai JS, Poon AS, Chua JK, Tham CC, Leung AT, Lam DS. Efficacy and safety of the Ahmed glaucoma valve implant in Chinese eyes with complicated glaucoma. *Br J Ophthalmol* 2000;84(7):718-721
- 13 Bayraktar Ş, Altan T, Özçelik F, Yılmaz ÖF. Results of Ahmed

Glaucoma Valve implantation in refractory glaucoma. T Oft Gaz 2003;33(2):204-209

- 14 Smith M, Buys YM, Trope GE. Second Ahmed valve insertion in the same eye. *J Glaucoma* 2009;18(4):336-340
- 15 Benson MT, Nelson ME. Cyclocryotherapy: a review of cases over a 10 year period. *Br J Ophthalmol* 1990;74(2):103-105
- 16 Caprioli J, Strang S, Spaeth G, Poryzees E. Cyclocryotherapy in the treatment of advanced glaucoma. *Ophthalmology* 1985;92 (7): 947-954
- 17 Bilge AH, Yıldırım E. Laser in the treatment of glaucoma. *T Klin J Ophthalmol* 1992;1(1):56-62
- 18 Kosoko O, Gaasterland DE, Pollack IP, Enger CL. Long-term outcome of initial ciliary ablation with contact diode laser transscleral cyclophotocoagulation for severe glaucoma. The Diode Laser Ciliary Ablation Study Group. *Ophthalmology* 1996;103(8):1294-1302 19 Bloom PA, Tsai JC, Sharma K, Miller MH, Rice NS, Hitchings
- RA, Khaw PT. "Cyclodiode". Transscleral diode laser cyclophotocoagulation in the treatment of advanced refractory glaucoma. *Ophthalmology* 1997;104(9):1508-1520

Ahmed 青光眼阀治疗难治性青光眼的长期疗效

Mahmut Kaya, Zeynep Ozbek, Aylın Yaman, Ismet Durak (作者单位:土耳其伊兹密尔, Dokuz Eylul 大学眼科) 通讯作者:Zeynep Ozbek. zeynep. ozbek@ deu. edu. tr

摘要

目的:评估 Ahmed 青光眼阀(Ahmed glaucoma valve, AGV) 植入治疗难治性青光眼的长期疗效及并发症。

方法:回顾性分析 13 例 13 眼接受 Ahmed 青光眼阀植入,最短随访 18mo 的难治性青光眼患者。所有患者均在术前及术后 1,3,6mo,1a 及 1a 以后行全面的眼科检查,眼压测量,记录并发症及抗青光眼的药物需求。

结果: 患者平均年龄 27.3±16.0 岁。所有患眼(100%)接受至少一次前置小切口手术。平均随访 61.3±30.8 mo。在少量药物的作用下,12 mo 时眼压由 35.0±7.0 mmHg 降至 18.2±7.9 mmHg,96 mo 时降至 17.0±4.1 mmHg,76.9%患者需其他辅助治疗以达到预期的成功疗效。最常见的并发症包括包裹性囊肿 8 眼(61.5%),置管脱出 4 眼(30.8%)。

结论:包裹性囊肿是最常见的并发症,阻碍了 Ahmed 青光眼阀植入治疗难治性青光眼。虽然囊肿被抗纤维化药物切除,但没有抗青光眼药物的治疗,眼压仍旧不能很好控制。

关键词:Ahmed 青光眼阀;包裹性囊肿;眼压;难治性青光眼