• Meta-Analysis •

Vitrectomy with internal limiting membrane peeling versus its flap insertion for macular hole in high myopia: a Meta-analysis

Ya-Jun Wu¹, Jie Rao¹, Kang-Rui Wu¹, Na Wu¹, Yi Cheng¹, Xiao-Xuan Xu¹, Li Yan¹, Yi Shao¹, Yu Tian², Xiao-Rong Wu¹

¹Department of Ophthalmology, the First Affiliated Hospital of Nanchang University, Nanchang 330006, Jiangxi Province, China

²Department of Ophthalmology, the Second Xiangya Hospital, Central South University, Changsha 410008, Hunan Province, China

Co-first authors: Ya-Jun Wu and Jie Rao

Correspondence to: Xiao-Rong Wu. Department of Ophthalmology, the First Affiliated Hospital of Nanchang University, Nanchang 330006, Jiangxi Province, China. wxr98021@126.com; Yu Tian. Department of Ophthalmology, the Second Xiangya Hospital, Central South University, Changsha 410008, Hunan Province, China. tianyu3734358@ csu.edu.cn

Received: 2019-05-19 Accepted: 2019-07-23

Abstract

• **AIM:** To compare the anatomic and functional outcomes between vitrectomy with internal limiting membrane (ILM) peeling and internal ILM flap insertion technique for high myopia macular hole (MH).

• **METHODS:** PubMed, Cochrane Library, EMBASE, and CNKI were systematically searched, and all studies involved MH were included. The closure rate of MH and the postoperative best-corrected visual acuity (BCVA) at 6mo after the initial surgery were the primary measures. All statistical tests were performed in Review Manager 5.3.

• **RESULTS:** Five studies that included 151 eyes of 151 patients were finally included, all of which were retrospectively comparative studies. Between the pars plana vitrectomy (PPV) with ILM peeling surgery and the ILM insertion technique, the latter had significantly better efficacy with respect to the closure rate of MH (OR=21.32, 95%Cl=7.25-62.67, P<0.001); However, regarding BCVA at 6mo after the initial surgery in MH, there was no statistical significance between the groups (OR=-0.04, 95%Cl=-0.22-0.14, P=0.66). In addition, regarding the rate of retinal reattachment after the initial surgery, the two different methods were not significantly different (OR=2.22, 95%Cl=0.34-14.32, P=0.4).

• **CONCLUSION:** Both ILM peeling and ILM insertion technique could significantly improve anatomic outcomes of MH in high myopia with or without retinal detachment (RD), and anatomic outcomes are more effective. However, there is no statistical significance in BCVA at 6mo after the initial surgery in MH, or in the rate of retinal reattachment after the first surgery, between the two methods.

• **KEYWORDS:** macular hole; high myopia; best-corrected visual acuity; retinal attachment; Meta-analysis

DOI:10.18240/ijo.2020.01.21

Citation: Wu YJ, Rao J, Wu KR, Wu N, Cheng Y, Xu XX, Yan L, Shao Y, Tian Y, Wu XR. Vitrectomy with internal limiting membrane peeling versus its flap insertion for macular hole in high myopia: a Meta-analysis. *Int J Ophthalmol* 2020;13(1):141-148

INTRODUCTION

A cular hole (MH) is a full-thickness neuroretinal defect that occurs in the retina. According to the International Vitreomacular Traction Study (IVTS), vitreous liquefaction will lead to posterior vitreous detachment and further progress to vitreous macular adhesion, which can eventually develop into pathological vitreous macular traction and MH, the latter usually will result in the damage to central vision. High myopia MH [axial length >26 mm or diopter (D) of at least $6^{[1]}$ is one of the most common types of MH, which can easily lead to retinal detachment (RD)^[2-3].

Vitrectomy with traditional internal limiting membrane (ILM) peeling technique is regarded as the gold standard treatment for MH; it works by completely relieving of the traction of the macula and increasing the flexibility of the retina^[4]. However, the ILM peeling technique may fail to close the hole, or may cause secondary MH or foveoschisis^[5-6]. Recently, an ILM insertion technique was developed; it has steadily grown in popularity as a modified method for treatment of high myopia MH. In fact, there are several different inverted ILM flap techniques, among them. Free ILM flap and inverted ILM flaps are most commonly used in the surgery. Morizane *et al*^[7] first reported the ILM insertion technique; they transplanted the free

ILM to fill the hole, and confirmed that the insertion technique was an effective approach for persistent refractory MHs, including in patients with high myopia MHs that did not close after conventional ILM peeling approach. In order to improve the cure rate of MH, Chen and Yang^[8] attempted to peel part of the ILM along the edge of the hole, taking care not to remove it completely, and then inverted the ILM and inserted it into the hole. Eventually they confirmed that compared to ILM peeling alone, the inverted ILM insertion technique could help improve the rate of closure of high myopia MHs.

However, there have not been large numbers of investigations to distinguish the outcomes such as the MH closure rate between conventional pars plana vitrectomy (PPV) combined with ILM peeling and PPV combined with ILM insertion into the MH. Thus, in order to determine which approach has better anatomic and functional outcomes after the initial operation, we performed a Meta-analysis to compare these two methods for the treatment of high myopia MH. We assessed MH closure rate and best-corrected visual acuity (BCVA) at 6mo after the initial surgery, as well as the rate of retinal reattachment in patients with high myopia MH combined with RD.

MATERIALS AND METHODS

This Meta-analysis was conducted according to the Preferred Reporting Items for Systematic Reviews and Meta-Analyses (PRISMA) guidelines.

Search Strategy In this Meta-analysis, all relevant studies were hunted from PubMed, Cochrane Library, Embase and CKNI (the largest database of science in China). We were searching the studies by using following terms: "macular hole" OR "retinal break" AND "high myopia" AND "internal limiting membrane peeling" OR "ILM flap insertion". Final search was carried out on June 2018. There were no restrictions in included articles' language and publishing year. Studies with available dates were included. Review, case report, meeting abstract and articles lacks comparing were excluded.

Criteria For Inclusion and Exclusion

Data inclusion The considering studies should fulfill following criteria: 1) comparing outcomes of patients treated with vitrectomy with conventional ILM peeling *vs* ILM flap insertion for MH in high myopia; 2) retrospective study reported the surgery treatment for MH in high myopia; 3) reporting the detailed and sufficient outcomes, such as the rate of MH closure and BCVA, and following-up's data.

By reading titles and abstracts, two independent investigators (Yan L and Wu N) roughly selected useful articles, also they read the full texts to choose those potential literatures in the Meta-analysis, which following above criteria.

Data extraction Two reviewers extracted information from included studies independently and rechecked carefully. Any disagreement regarding eligibility during the extraction

was discussed by the two reviewers and had been resolved. The data from selected studies included the first author, publication year, country, trial type, age, gender, axial length number of subjects, surgical procedures, gas used, closure rate preoperative and postoperative BCVA. The exclusive criteria as follows: 1) the study was designed "as reviews but without primary outcomes" or "case reports" or "meeting abstracts"; 2) the study was prospective multicenter randomized controlled trial (RCT); 3) the research objects were animals rather than human; 4) the operative date was poor or unavailable in the literatures. In order to get high-quality studies, two independent reviewers participated in excluding articles following above criteria.

Statistical Analysis Cochrane Collaboration's Review Manager Software (RevMan Version 5.3, Cochrane Community) was used for data analysis. We analyzed dichotomous variables: the closure rate of MH by using estimation of odds ratios (OR) with a 95% confidence interval (CI). For continuous outcome data like BCVA, we converted these data to the mean and standard deviation by using the method reported by Hozo *et al*^[9]. Statistical heterogeneity among studies was evaluated with the *Q* test and *I*² statistic, and *P*<0.1 and *I*²>50% indicating significant heterogeneity. If *P*<0.1 and *I*²>50%, a random-effects model was used for the Meta-analysis; otherwise, the fixed-effect model was used. Publication bias was evaluated by using a funnel plot.

RESULTS

Selection of Studies In total, 1052 articles were initially identified; 1003 of these were identified in database searches, while 49 records were found through other sources. After removal of duplicate records, 670 studies were retained; following application of the inclusion and exclusion criteria, 5 articles, which were all retrospective studies, were used in this analysis^[8,10-13]. The process is illustrated in greater detail in the flow diagram of Figure 1.

Characteristics and Baseline of the Included Studies This Meta-analysis included 5 studies, which involved 151 eyes; 62 eyes underwent ILM flap insertion, while 89 eyes underwent conventional ILM peeling. The characteristics of these eyes are listed in Table 1, including age, sex, presence or absence of RD, and axial length. Intraoperative staining of the ILM was performed by indocyanine green (ICG), brilliant blue G (BBG) or triamcinolone acetonide (TA); gas tamponade involving sulfur hexafluoride (SF₆) or perfluoropropane (C_3F_8), and silicone oil (SO) was used after ILM peeling.

All studies were retrospective analyses; two were performed in Japan, three in Taiwan, China (Table 1). Table 2 depicts the quality of studies included in this Meta-analysis; total scores ranged from 14 to 18, generally speaking, the quality of researches were moderate to good.

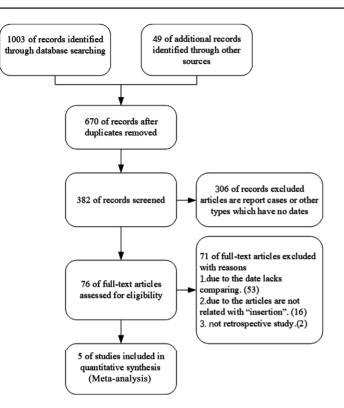

Figure 1 Flow diagram of the literature search strategy.

Outcomes of the Meta-analysis Figure 2 shows forest plots comparing the results of the ILM insertion group with those of the ILM peeling group; the rate of closure of MH in the ILM insertion group was significantly better than that of the ILM peeling group in all studies (OR=21.32, 95%CI=7.25-62.67, P<0.001, Figure 2A), with no heterogeneity $(I^2=0, I^2=0)$ P=0.73, Figure 2A). In the subgroup Meta-analysis of patients with MH combined with RD, 4 studies were finally included; there was no significant difference in the rate of retinal reattachment of the MH between the ILM insertion and ILM peeling groups (OR=2.22, 95%CI=0.34-14.32, P=0.4, Figure 2B); no heterogeneity was detected ($I^2=0$, P=0.83, Figure 2B). In order to determine which method could more clearly improve BCVA, we constructed two subgroups, preoperative BCVA and postoperative BCVA (6mo after the initial surgery); we used these groups to compare the effect between the conventional surgery and the insertion technique. The Figure 2 shows that preoperative BCVA was recorded in all 5 studies; there was no statistically significant difference between the techniques (OR=0.07, 95%CI=-0.09-0.22, P=0.4, Figure 2C). The postoperative BCVA also showed no significant difference between the ILM insertion and ILM peeling groups (OR= -0.04, 95%CI=-0.22-0.14, P=0.66, Figure 2D); both subgroups exhibited heterogeneity (preoperative group, $I^2=11\%$, P=0.34, Figure 2C; postoperative group, $I^2=54\%$, P=0.07, Figure 2D). Because the postoperative group showed high heterogeneity $(I^2 > 50\%)$, a random model was used.

Additionally, in the subgroup of MH combined with RD, due to the cumulative effect, two articles were excluded by Review

Table 1 Characteristics of the included studies	steristics of	the inclu	ded studies								
Study, year	Country	Study type	Groups	No. of eyes	No. of Female/ eyes male	Retinal detachment	Area of RD within/beyond arcade	Age (y)	Axial length (mm)	Dye of ILM stained	Tamponade agents
Chen <i>et al</i> ^[8] , 2016	Taiwan, Chine	Retro	Retro Inverted ILM insertion	20	16/4	20	11/9	62.06±8.90	28.40 ± 1.94	ICG (20)	C_3F_8
0107	CIIIIa		ILM peeling	20	14/6	20	10/10	60.53±8.78	29.35±1.88	ICG (20)	C_3F_8
Baba <i>et al</i> ^[10] ,	Japan	Retro	Inverted ILM insertion	10	5/5	10	6/4	73.00±96.67	$28.98{\pm}1.31$	BBG(10)	C_3F_8
/ 107			ILM peeling	11	8/3	11	7/4	69.75±91.70	30.17 ± 1.68	BBG (11)	C_3F_8
Wu et $al^{[11]}$,	Taiwan,	Retro	Inverted ILM insertion	9	3/3	0	·	62.33±4.18	31.02 ± 0.81	ICG (6)	C_3F_8
/ 107	CIIIIa		ILM peeling	8	6/2	0	ı	57.88±12.58	30.45 ± 0.67	ICG (8)	C_3F_8
Wakabayashi	Japan	Retro	Inverted ILM insertion	13	11/2	13	5/8	67.80 ± 9.90	29.40 ± 0.90	BBG (10)/ICG (1)/TA (2)	SF ₆ (10)/C ₃ F ₈ (1)/SO (2)
et al. ', 2010			ILM peeling	36	34/2	36	7/29	69.20±9.10	29.60±1.50	29.60±1.50 BBG (19)/ICG (10)/TA (7) SF ₆ (10)/C ₃ F ₈ (24)/SO (2)	SF ₆ (10)/C ₃ F ₈ (24)/SO (2)
Chen <i>et al</i> ^[13] ,	Taiwan,	Retro	Free ILM flap insertion	13	5/8	13	10/3	65.5±7.7	29.75±2.21	ICG (13)	$\mathrm{SF}_6/\mathrm{C}_3\mathrm{F}_8$
2018	China	01001	ILM peeling	14	5/9	14	12/2	62.4±8.6	29.45±1.58	ICG (14)	SF ₆ /C ₃ F ₈

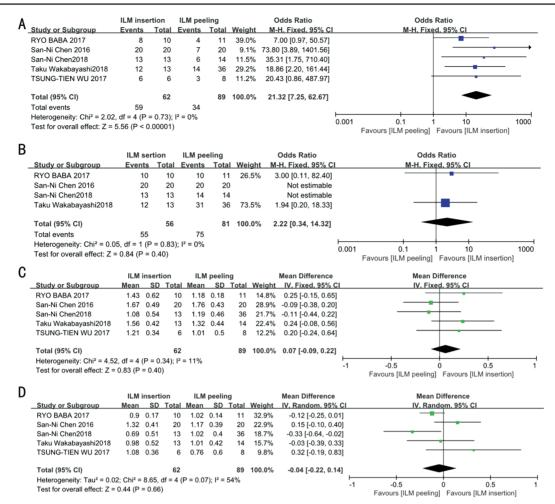

Figure 2 Forest plots of anatomic and functional outcomes of MH in high myopia after the first surgery A: The closure rate of MH of the all 5 studies; B: The retinal reattachment of MH of patients with RD; C: Preoperative BCVA of the all 5 studies; D: Postoperative BCVA later 6mo after the first surgery.

Methodological item for non-randomized studies	Chen <i>et al</i> ^[8] , 2016	Baba <i>et al</i> ^[10] ,	Wu <i>et al</i> ^[11] , 2017	Wakabayashi <i>et al</i> ^[12] ,	Chen <i>et al</i> ^[13] , 2019
	2016	2017	2017	2018	2018
1. A clearly stated aim	2	2	2	2	2
2. Inclusion of consecutive patients	2	2	2	2	2
3. Prospective collection of data	2	0	1	2	2
4. Endpoints appropriate to the aim of the study	2	2	2	2	2
5. Unbiased assessment of the study endpoint	0	0	0	0	0
6. Follow-up period appropriate to the aim of the study	2	2	2	0	2
7. Loss to follow up less than 5%	2	2	2	2	2
8. Prospective calculation of the study size	0	0	0	0	0
9. An adequate control group	2	2	2	2	2
10. Contemporary groups	0	0	0	0	0
11. Baseline equivalence of groups	2	2	2	0	2
12. Adequate statistical analyses	2	2	2	2	2
Total score	18	16	17	14	18

manager $5.3^{[8,13]}$; their rates of retinal reattachment in MH were 100% in both the ILM insertion and ILM peeling groups, such that ORs could not be calculated.

Testing for Publication Bias Figure 3 shows all four funnel plots for the closure rate, preoperative and postoperative

BCVA, and retinal reattachment; none of these data exhibited obvious asymmetries, indicating that there was no serious publication bias in the included studies.

DISCUSSION

In this Meta-analysis, we included 5 studies that all compared

Int J Ophthalmol, Vol. 13, No. 1, Jan.18, 2020 www.ijo.cn Tel: 8629-82245172 8629-82210956 Email: jjopress@163.com

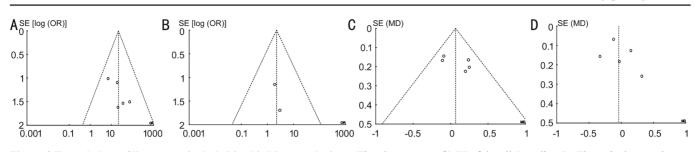

Figure 3 Funnel plots of literatures included in this Meta-analysis A: The closure rate of MH of the all 5 studies; B: The retinal reattachment of MH of patients with RD; C: Preoperative BCVA of the all 5 studies; D: Postoperative BCVA later 6mo after the first surgery.

the effects of the methods for surgical treatment of high myopia MH between the conventional ILM peeling technique and the modified ILM insertion technique. In total, 151 eves of 151 patients were evaluated regarding the postoperative closure rate of the hole, which is the most critical ophthalmic examination result; moreover, we evaluated the preoperative and postoperative BCVA (6mo after the initial surgery). Additionally, we performed subgroup analysis regarding the rate of retinal reattachment after the initial surgery, among patients who exhibited MH combined with RD, which included the data from 4 studies. Many studies of ILM insertion have reported^[8,10-13] that the ILM insertion technique could improve the closure rate, compared with that of conventional PPV with ILM peeling. In cases where the hole remained open after the initial operation, surgeons could choose to use the ILM flap to fill the hole; for treatment of recurrent and chronic patients, this modified technique could help to close the hole and to improve visual function^[14]. In our study, the forest plot revealed that the insertion technique was better (P<0.05). However, regarding the rate of retinal reattachment after the initial surgery and the postoperative BCVA, there were no significant differences (P>0.05); the subgroup with high myopia MH with RD, a small amount of eyes were included, which may have led to the results of the forest plot (P>0.05).

Kelly and Wendel^[15] first reported operative treatment for MH, which comprised PPV. Before that report, MH was considered incurable; Yooh et al^[16] then demonstrated that ILM peeling combined with PPV was more effective for treatment of MH. Recently, this surgical method has been used for high myopia MH, with or without RD^[17-19]. The surgical procedures have become standardized; thus, after the completion of PPV, experienced surgeons would use dye to identify the ILM, which was then peeled carefully in a circular manner around the hole by use of an ILM forceps, and completely removed from the retina. After fluid-gas exchange (injection of perfluoropropane gas tamponade or other gas into the vitreous cavity), patients were instructed to remain in the face-down position for approximately 2wk postoperatively; then, ophthalmic examination results were checked. Studies have shown a good anatomic outcome using simple MH; the approximate postoperative closure rate could reach $88\%^{[20-21]}$; despite this considerable success in closure rate, an unavoidable failing rate could not be ignored, such that the hole may continue opening after operation. Additionally, for patients with MH combined with RD, the closure rate varied from $10\%-70\%^{[22]}$. Importantly, the ILM peeling approach often led to poor functional outcomes, especially with regard to postoperative visual outcomes^[23-24]; some complications, such as outer retinal cysts, appeared after surgery because of leaking tissue in the subfoveal area^[23].

In order to resolve patients' frustrations, reduce complications, and improve the success rate of the operations, many operators attempted to modify surgical processes, which were based on the traditional standard surgery method. In 2010, Michalewska et al^[25] first reported the inverted ILM technique; they speculated that this modified technique could improve both anatomic and functional outcomes. The process of PPV was identical to that of the conventional technique. With respect to the ILM, Michalewska et al^[25] peeled it around the hole for approximately 2 disc diameters; then, instead of completely removing the peeled ILM, they maintained a few fringes of ILM that were attached to the edge of the hole. In the next step, the ILM was inverted sufficiently to cover the surface of the hole; in this manner, glial cells might proliferate and then fill in the hole, resulting in ultimate closure of the hole. Furthermore, the ILM insertion technique was also a modified technique, similar to the classic inverted method; the primary difference was the processing procedure used for the ILM, such that the ILM was used to fill the hole, rather than to cover it. The Japanese ophthalmologists, Chen et al^[8,13] performed multiple investigations of the insertion technique; in another study, they used the free ILM flap to treat chronic and persistent MH. After some effective surgeries, they found that, in patients who had MH combined with RD, the insertion technique had a higher closure rate than the conventional ILM peeling technique; moreover, insertion of double ILM could fix it well into the hole. Furthermore, many other ophthalmologists used the inverted ILM flap to fill and close the hole^[6,21,26-28]. However, the submacular retinal pigment epithelium (RPE) exhibited atrophy 1wk after insertion of the ILM flap into the hole. Imai

and Azumi^[26] speculated that the insertion technique may cause this condition. Fortunately, Chen and Yang^[8] determined that the dye agent, ICG, was the source of the atrophy; clinicians should rinse away the ICG as soon as possible, because the toxicity of ICG may cause RPE atrophy. In contrast, change other safe one like BBG was better.

Notably, simply covering the surface of hole with ILM was worse than filling it^[29], especially when the hole was particularly large or persisted postoperatively. Many studies have reported that the insertion technique has better anatomic and functional outcomes^[13,30]. According to the study by Park *et al*^[29] in some complex types of MH, such as big MH and high myopia MH, the insertion technique showed better recovery of the photoreceptor layers, compared with the classic inverted technique; moreover, the insertion technique also exhibited better visual outcome after surgery. Baba *et al*^[10] believed that keeping the glial cells in the hole during surgery may facilitate the closure of the hole for high myopia MH. Rossi *et al*^[31] investigated speculated that using the ILM flap to fill the hole could improve the closure rate more effectively than the classic inverted technique.

Importantly, the insertion technique has some advantages that are absent from the inverted covering technique. Previously, there was a Meta-analysis comparing the conventional peeling technique with the inverted technique by Yuan *et al*^[32]; they showed that the inverted technique had a better effect on the closure rate at 6mo after the initial surgery, compared with the conventional technique; however, it did not result in better visual outcomes. The current insertion technique has thus far lacked a systematic comparison with the conventional gold standard technique. Yet, some interesting literatures have filled this gap. Currently, the ILM, which is used to fill the hole, has two types of ILM insertion technique, free ILM flap or inverted ILM flap. Of course, the latter approach was modified on the basis of the inverted covering technique. Zheng *et al*^[33] randomly distributed 38 patients with high myopia MH into two groups; group 1 used the conventional PPV with ILM peeling technique, group 2 used the inverted ILM insertion technique. They found that the patients in group 2 had fewer complications and a better closure rate at 3mo after the initial surgery. Moreover, the insertion technique was concluded to be more effective and safer. Chen et al^[13] used the free ILM flap, inserted into the hole of high myopia MH patients; after the operations, they found that this new technique had a higher closure rate than ILM peeling. However, in a recent study, Velez-Montoya et al^[34] also used free ILM flap to fill the hole, and compared their findings with the postoperative effect of conventional ILM peeling. Notably, regarding the postoperative closure rate, that of the free flap technique was approximately 85% less than that of the conventional ILM peeling technique (91%); they speculated that the small number of patients may have contributed to this unusual finding.

In order to eliminate disputes, in this Meta-analysis, we searched studies comparing the ILM peeling and ILM insertion techniques. We systematically compared the anatomic and functional outcomes between these two techniques for patients with high myopia MH after the initial surgery, in order to ensure that this new modified technique would improve both anatomic and functional outcomes. We found 5 studies that concluded the ILM insertion technique could improve both closure rate and visual condition; among these 5 studies, 4^[8,10,12-13] included patients with RD, and showed that the rate of retinal reattachment was higher when using the insertion technique. After statistical analysis, we concluded that the insertion technique was the better choice, as it can provide a higher closure rate; however, the postoperative BCVA at 6mo after surgery was not statistically different between the two methods. We suspect that this may be due to the small number of patients. The deficiencies in our study were the limited data available to analyze retinal reattachment between the two groups. Notably, of the 4 studies that included patients with high myopia MH combined with RD, the patients all exhibited retinal reattachment after surgery in ILM peeling and ILM insertion technique; we could not find a statistical difference between the two groups.

These results are representative and rigorous; surgeons may consider that, for patients with high myopia MH, the ILM insertion technique is a better method for hole closure.

The ILM insertion technique had better anatomical outcome with regard to closure rate for patients with high myopia MH, with or without RD; however, functional outcomes, such as BCVA or retinal reattachment, were similar to those of traditional ILM peeling. Additional studies with more patients may be needed to confirm these findings.

ACKNOWLEDGEMENTS

Foundations: Supported by National Natural Science Foundation of China (No.81760179, No.81360151); Natural Science Foundation of Jiangxi Province (No.20171BAB205046); Key Foundation of Education Department of Jiangxi Province (No.GJJ160033); Health Development Planning Commission Science Foundation of Jiangxi Province (No.20185118); Foundation of Science and Technology Supported by Jiangxi Province (No.20141BBG70027); Chinese Medicine Research Project of Jiangxi Health and Family Planning Commission (No.2017A001); Jiangxi Province Grass-Roots Health Appropriate Technology Spark Promotion Project (No.20188007); Jiangxi Provincial Health and FP General Plan (No.20141031); General Project of Jiangxi Provincial Education Department (No.GJJ13147). Conflicts of Interest: Wu YJ, None; Rao J, None; Wu KR, None; Wu N, None; Cheng Y, None; Xu XX, None; Yan L, None; Shao Y, None; Tian Y, None; Wu XR, None. REFERENCES

- 1 Young TL, Ronan SM, Drahozal LA, Wildenberg SC, Alvear AB, Oetting WS, Atwood LD, Wilkin DJ, King RA. Evidence that a locus for familial high myopia maps to chromosome 18p. *Am J Hum Genet* 1998;63(1):109-119.
- 2 Margheria RR, Schepens CL. Macular breaks. 1. Diagnosis, etiology, and observations. *Am J Ophthalmol* 1972;74(2):219-232.
- 3 Panozzo G, Mercanti A. Optical coherence tomography findings in myopic traction maculopathy. Arch Ophthalmol 2004;122(10):1455-1460.
- 4 Sayanagi K, Ikuno Y, Tano Y. Tractional internal limiting membrane detachment in highly myopic eyes. *Am J Ophthalmol* 2006;142(5): 850-852.
- 5 Ho TC, Chen MS, Huang JS, Shih YF, Ho H, Huang YH. Foveola nonpeeling technique in internal limiting membrane peeling of myopic foveoschisis surgery. *Retina* 2012;32(3):631-634.
- 6 Kuriyama S, Hayashi H, Jingami Y, Kuramoto N, Akita J, Matsumoto M. Efficacy of inverted internal limiting membrane flap technique for the treatment of macular hole in high myopia. *Am J Ophthalmol* 2013;156(1):125-131.e1.
- 7 Morizane Y, Shiraga F, Kimura S, Hosokawa M, Shiode Y, Kawata T, Hosogi M, Shirakata Y, Okanouchi T. Autologous transplantation of the internal limiting membrane for refractory macular holes. *Am J Ophthalmol* 2014;157(4):861-869.e1.
- 8 Chen SN, Yang CM. Inverted internal limiting membrane insertion for macular hole-associated retinal detachment in high myopia. *Am J Ophthalmol* 2016;162:99-106.el.
- 9 Hozo SP, Djulbegovic B, Hozo I. Estimating the mean and variance from the median, range, and the size of a sample. *BMC Med Res Methodol* 2005;5:13.
- 10 Baba R, Wakabayashi Y, Umazume K, Ishikawa T, Yagi H, Muramatsu D, Goto H. Efficacy of the inverted internal limiting membrane flap technique with vitrectomy for retinal detachment associated with myopic macular holes. *Retina* 2017;37(3):466-471.
- 11 Wu TT, Kung YH, Chang CY, Chang SP. Surgical outcomes in eyes with extremely high myopia for macular hole without retinal detachment. *Retina* 2018;38(10):2051-2055.
- 12 Wakabayashi T, Ikuno Y, Shiraki N, Matsumura N, Sakaguchi H, Nishida K. Inverted internal limiting membrane insertion versus standard internal limiting membrane peeling for macular hole retinal detachment in high myopia: one-year study. *Graefes Arch Clin Exp Ophthalmol* 2018;256(8):1387-1393.
- 13 Chen SN, Hsieh YT, Yang CM. Multiple free internal limiting membrane flap insertion in the treatment of macular hole-associated retinal detachment in high myopia. *Ophthalmologica* 2018;240(3): 143-149.
- 14 Iwakawa Y, Imai H, Kaji H, Mori Y, Ono C, Otsuka K, Miki A, Oishi M. Autologous transplantation of the internal limiting membrane for refractory macular hole following ruptured retinal arterial

macroaneurysm: A case report. Case Rep Ophthalmol 2018;9(1):113-119.

- 15 Kelly NE, Wendel RT. Vitreous surgery for idiopathic macular holes. Results of a pilot study. Arch Ophthalmol 1991;109(5):654-659.
- 16 Yooh HS, Brooks HL Jr, Capone A Jr, L'Hernault NL, Grossniklaus HE. Ultrastructural features of tissue removed during idiopathic macular hole surgery. *Am J Ophthalmol* 1996;122(1):67-75.
- 17 García-Arumí J, Martinez V, Puig J, Corcostegui B. The role of vitreoretinal surgery in the management of myopic macular hole without retinal detachment. *Retina* 2001;21(4):332-338.
- 18 Kadonosono K, Yazama F, Itoh N, Uchio E, Nakamura S, Akura J, Sawada H, Ohno S. Treatment of retinal detachment resulting from myopic macular hole with internal limiting membrane removal. *Am J Ophthalmol* 2001;131(2):203-207.
- 19 Kuhn F. Internal limiting membrane removal for macular detachment in highly myopic eyes. Am J Ophthalmol 2003;135(4):547-549.
- 20 Williamson TH, Lee E. Idiopathic macular hole: analysis of visual outcomes and the use of indocyanine green or brilliant blue for internal limiting membrane peel. *Graefes Arch Clin Exp Ophthalmol* 2014;252(3):395-400.
- 21 Michalewska Z, Michalewski J, Dulczewska-Cichecka K, Adelman RA, Nawrocki J. Temporal inverted internal limiting membrane flap technique Versus Classic Inverted Internal Limiting Membrane Flap Technique: A Comparative Study. *Retina* 2015;35(9):1844-1850.
- 22 Oie Y, Emi K, Takaoka G, Ikeda T. Effect of indocyanine green staining in peeling of internal limiting membrane for retinal detachment resulting from macular hole in myopic eyes. *Ophthalmology* 2007;114(2):303-306.
- 23 Michalewska Z, Michalewski J, Cisiecki S, Adelman R, Nawrocki J. Correlation between foveal structure and visual outcome following macular hole surgery: a spectral optical coherence tomography study. *Graefes Arch Clin Exp Ophthalmol* 2008;246(6):823-830.
- 24 Michalewska Z, Michalewski J, Nawrocki J. Diagnosis and evaluation of macular hole with the HRT 2 retina module. *Ophthalmologe* 2007;104(10):881-888.
- 25 Michalewska Z, Michalewski J, Adelman RA, Nawrocki J. Inverted internal limiting membrane flap technique for large macular holes. *Ophthalmology* 2010;117(10):2018-2025.
- 26 Imai H, Azumi A. The expansion of RPE atrophy after the inverted ILM flap technique for a chronic large macular hole. *Case Rep Ophthalmol* 2014;5(1):83-86.
- 27 Shin MK, Park KH, Park SW, Byon IS, Lee JE. Perfluoro-n-octaneassisted single-layered inverted internal limiting membrane flap technique for macular hole surgery. *Retina* 2014;34(9):1905-1910.
- 28 Michalewska Z, Michalewski J, Dulczewska-Cichecka K, Nawrocki J. Inverted internal limiting membrane flap technique for surgical repair of myopic macular holes. *Retina* 2014;34(4):664-669.
- 29 Park JH, Lee SM, Park SW, Lee JE, Byon IS. Comparative analysis of large macular hole surgery using an internal limiting membrane insertion versus inverted flap technique. *Br J Ophthalmol* 2019;103(2):245-250.

- 30 Chen SN, Yang CM. Double internal limiting membrane insertion for macular hole-associated retinal detachment. *J Ophthalmol* 2017;2017:3236516.
- 31 Rossi T, Gelso A, Costagliola C, Trillo C, Costa A, Gesualdo C, Ripandelli G. Macular hole closure patterns associated with different internal limiting membrane flap techniques. *Graefes Arch Clin Exp Ophthalmol* 2017;255(6):1073-1078.
- 32 Yuan J, Zhang LL, Lu YJ, Han MY, Yu AH, Cai XJ. Vitrectomy with internal limiting membrane peeling versus inverted internal limiting membrane flap technique for macular hole-induced retinal detachment: a systematic review of literature and meta-analysis. *BMC Ophthalmol*

2017;17(1):219.

- 33 Zheng Y, Kang M, Wang H, Liu HY, Sun T, Sun XD, Wang FH. Inverted internal limiting membrane insertion combined with air tamponade in the treatment of macular hole retinal detachment in high myopia: study protocol for a randomized controlled clinical trial. *Trials* 2018;19(1):469.
- 34 Velez-Montoya R, Ramirez-Estudillo JA, Sjoholm-Gomez de Liano C, Bejar-Cornejo F, Sanchez-Ramos J, Guerrero-Naranjo JL, Morales-Canton V, Hernandez-Da Mota SE. Inverted ILM flap, free ILM flap and conventional ILM peeling for large macular holes. *Int J Retina Vitreous* 2018;4:8.