• Monograph •

25–gauge transconjunctival diagnostic vitrectomy in suspected cases of intraocular lymphoma: a case series and review of the literature

Mozhgan Rezaei Kanavi¹, Masoud Soheilian¹, Sayed Bagher Hosseini², Amir A. Azari³

¹Ophthalmic Research Center, Shahid Beheshti University of Medical Sciences, Tehran 1666663111, Iran ²Central Eye Bank of Iran, Tehran 1968876711, Iran ³Cornea Service, Wills Eye Hospital, Philadelpheia 19107,

USA **Correspondence to:** Mozhgan Rezaei Kanavi. Ophthalmic Research Center, Shahid Beheshti University of Medical Sciences, No 23, Paydarfar-9th Boostan St., Pasdaran Ave, Tehran 1666663111, Iran. mrezaie47@yahoo.com Received: 2013-09-17 Accepted: 2014-04-22

Abstract

• AIM: To report the cytology results of 25 –gauge transconjunctival (25G –TSV) diagnostic vitrectomy in cases suspicious for intraocular lymphoma (IOL), and compare the results to those reported in the literature.

• METHODS: Clinical and cytopathological records of 18 vitreous biopsy specimens obtained *via* 25G –TSV diagnostic vitrectomy in 12 patients suspicious for IOL were reviewed retrospectively. A review of the literature in regards to the diagnostic yields of vitreous specimens obtained *via* 25 –gauge and 20 –gauge diagnostic vitrectomy in suspected cases of IOL was performed.

• RESULTS: Eighteen eyes from 12 patients with clinical suspicion of IOL underwent diagnostic 25G –TSV. The cytopathological investigations demonstrated IOL in 15 eyes (83.3%). Vitreous analysis was non-diagnostic in 3 eyes (16.7%).

• CONCLUSION: Twenty -five -gauge diagnostic vitrectomy yields adequate sample for cytological evaluation of the vitreous in cases suspicious for IOL. The diagnostic results of the 25G -TSV in the current study are superior to those reported for 20 -gauge vitrectomy but equivalent to those reported for 25G-TSV in the published literature.

• **KEYWORDS:** 25-gauge vitrectomy; 20-gauge vitrectomy;

intraocular lymphoma

DOI:10.3980/j.issn.2222-3959.2014.03.33

Kanavi MR, Soheilian M, Hosseini SB, Azari AA. 25-gauge transconjunctival diagnostic vitrectomy in suspected cases of intraocular lymphoma: a case series and review of the literature. *Int J Ophthalmol* 2014;7(3):577–581

INTRODUCTION

ntraocular lymphomas (IOLs) are a heterogeneous group of intraocular malignancies that are subdivided into primary vitreoretinal lymphomas, primary uveal lymphomas, and secondary uveal lymphomas. Primary vitreoretinal lymphoma as a subset of primary central nervous system lymphoma is the most common form of IOL. It is usually characterized by proliferation of large B-cells, but in rare instances it may be secondary to proliferation of T cells^[1-3]. IOLs occur rarely and have poor prognosis, therefore, early diagnosis and prompt treatment can significantly influence the survival of the afflicted patients ^[4,5]. These tumors often present with clinical features of vitritis and/or chronic granulomatous panuveitis, requiring a vitreous biopsy for definitive diagnosis and subsequent management ^[6-8]. Prior to implementation of vitrectomy techniques for obtaining vitreous samples, fine needle aspiration biopsy was the method of choice in uveitic eyes suspicious for having IOL. This technique, however, was associated with a high rate of false negative results^[9,10]. Diagnostic vitrectomy is a powerful tool for early detection of IOL and appears to be superior to fine needle aspiration biopsy. Diagnostic vitrectomy may be performed with either 20-gauge or 25-gauge techniques, both of which are known to produce sufficient amounts of vitreous with good preservation of cellular integrity necessary for cytopathological analysis [8,11-15] However, 25-gauge transconjunctival vitrectomy (25G-TSV) has some advantages over the standard 20-gauge vitrectomy. The 25G-TSV is performed transconjunctivally, eliminating the need for peritomy and due to the small size of the scleral incisions, no sutures are necessary. These in turn decrease the operating time, hasten patient recovery, and reduce the post-operative inflammation ^[16-20]. Although the safely and efficacy of 25G-TSV is well established, many surgeons remain uncertain about the utility of the 25G-TSV as a diagnostic tool^[8]. This study demonstrates that 25-G TSV is adequate for obtaining vitreous specimens necessary for cytological analysis in cases suspicious for IOL. In addition, we reviewed the current literature with regards to the diagnostic results of 20- and 25-gauge vitrectomies in IOL.

25-gauge diagnostic vitrectomy in intraocular lymphomas

Case	Sex	Age(a)	Eye	Clinical diagnosis	Cytological diagnosis
1	F	67	OU	Bilateral granulomatous uveitis, suspicious for IOL	Bilateral Intraocular DLBCL
2	F	60	OU	Suspicious for IOL	Bilateral Intraocular DLBCL
3	F	45	OU	Suspicious for Intraocular lymphoma History of CNS lymphoma	Bilateral Intraocular DLBCL
4	F	53	OD	Suspicious for Intraocular lymphoma	Non-specific chronic inflammation
5	Μ	57	OS	Suspicious for IOL	Intraocular DLBCL
6	М	30	OD	Bilateral chronic uveitis, suspicious for IOL	Intraocular DLBCL
7	F	78	OU	Suspicious for IOL History of Mycosis Fungoides	Bilateral Intraocular T-cell lymphoma
8	Μ	60	OS	Suspicious for IOL	Hypocellular specimen
9	F	64	OS	Suspicious for IOL	Non-specific chronic inflammation
10	М	35	OU	Suspicious for IOL	Bilateral Intraocular DLBCL
11	F	57	OD	Chronic bilateral panuveitis, suspicious for IOL	Intraocular DLBCL
12	F	51	OU	Suspicious for IOL	Bilateral Intraocular DLBCL

Table 1 Summary of demographic data and clinical and cytological diagnoses for 18 eyes from 12 patients who underwent transconjunctival sutureless 25-gauge diagnostic vitrectomy

F: Female; M: Male; IOL: Intraocular lymphoma; DLBCL: Diffuse large B cell lymphoma; OD: Right eye; OS: Left eye; OU: Both eyes.

SUBJECTS AND METHODS

Subjects After obtaining approval from the ethics committee of Ophthalmic Research Center, a retrospective non-comparative study was performed on the medical and cytopathological records of 18 vitreous biopsy specimens received at the ocular pathology laboratory of Shahid Beheshti University of Medical Sciences in Tehran, Iran, between June 2006 and April 2011. The specimens were obtained *via* 25-gauge vitrectomy from 12 patients with chronic posterior or panuveitis, which were recalcitrant to corticosteroid therapy, and were suspicious for IOL.

Methods The neat and diluted vitreous samples were fixed in 10% formalin and rapidly transferred to the pathology laboratory. Cytospins and cytoblocks were prepared and thin sections were taken from the cytoblocks. The specimens were stained with hematoxylin & eosin, May-Grünewald-Giemsa, Gram, and Periodic acid-Schiff stains. Furthermore, immunohistochemical stainings for CD3, CD20, and CD79a were performed. The cytopathological diagnoses were categorized into two groups: 1) intraocular lymphoma and 2) nonspecific and/or non-diagnostic vitreous fluid analysis. Specimens that showed a dominance of atypical B cells based on morphology and immune reactivity for CD20 and CD79a, or a dominance of atypical T cells based on cytomorphology and immune-phenotyping for CD3 were considered intraocular lymphoma. Nonspecific and/or non-diagnostic vitreous specimens were defined as the presence of either nonspecific chronic inflammation, when there was no atypia or lymphoid monoclonality, or the vitreous specimen was hypocellular. Microbiological cultures were obtained in all specimens.

We also performed a comprehensive review of the literature by searching the PubMed and ISI web of knowledge to identify the published articles on 20- and 25-gauge diagnostic vitrectomy in cases of uveitis suspicious for malignancy. We used the following keywords for our search: "intraocular lymphoma", "diagnostic vitrectomy", "vitrectomy and intraocular lymphoma", "25-gauge vitrectomy", "20-gauge vitrectomy", and "sutureless vitrectomy". The titles, abstracts, and the texts were reviewed to determine potentially eligible studies. The variables in our study included patient age, gender, the rate of IOL established by positive vitreous fluid analysis, and the rate of nonspecific and/or non-diagnostic vitreous specimens.

RESULTS

We reviewed the post-vitrectomy cytological diagnosis of 18 eyes from 12 patients with a mean age of 54.8 ± 13.3 y (age range 30-78y, F:M ratio 2:1) suspicious for IOL, who underwent 25G-TSV. The clinical and cytological data, as well as patient demographics, are summarized in Table 1.

No post-operative complications, such as hypotony, endophthalmitis, cataract, glaucoma, and retinal tear or detachment developed in any of the cases in our series. Microbiological cultures were negative in all vitreous samples.

Six patients underwent bilateral vitrectomy while the rest underwent unilateral vitrectomy. Based on cytomorphology and immune phenotypic features, IOL was demonstrated in 15 eyes (83.3%) of nine patients (75%); 13 eyes from eight patients were diagnosed as having diffuse large B-cell lympohoma and 2 eyes from one patient was diagnosed with intraocular T-cell lymphoma (Figure 1). Cytopathologic examinations in cases with intraocular diffuse large B-cell lymphoma disclosed the presence of atypical lymphoid cells with large irregular nuclei and predominant immune reactivity for CD20 and CD79a. The lymphoid infiltrate in vitreous specimens with intraocular T-cell lymphoma was composed of large atypical lymphoid cells with diffuses immune reactivity for CD3 and lack of immune reactivity for CD20. Vitreous cytologic analysis was nonspecific and/or

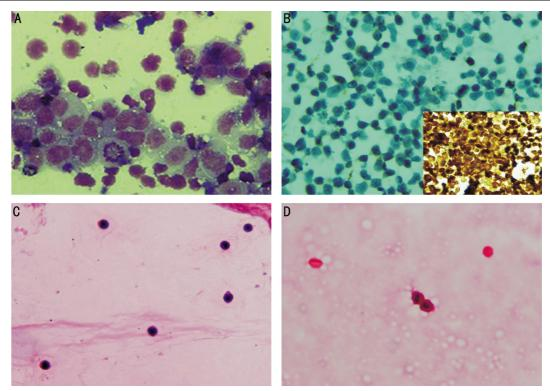

Figure 1 Photomicrographs of vitreous cytopathology in patients with clinical suspicion of IOL A: Diffuse large B-cell lymphoma in case 1 with aggregation of large pleomorphic mononuclear cells with irregular nuclei, prominent nucleoli and atypical mitosis in a vitreous cytospin preparation (Giemsa stain, $\times 1000$); B: Intraocular T cell lymphoma in case 7 with the presence of atypical lymphoid cells with mitosis, lack of immune-reactivity for CD20 ($\times 400$) and diffuse immune-reactivity (inset) for CD3 ($\times 600$); C: Nonspecific chronic inflammation in case 4 with the presence of small lymphocytes and no atypical features (hematoxylin & eosin, $\times 400$); D: Non-diagnostic and hypocellular vitreous specimen in case 8 with the presence of few red blood cells and few macrophage-like cells (hematoxylin & eosin, $\times 400$).

Table 2 Di	agnostic res	sults of vitreous	analysis harves	sted <i>via</i> 25G-TS	V versus 20-gau	ige diagnostic	vitrectomy in	n cases suspe	cted for
IOL									n(%)
T T ¹		1.0		G11 · 11	1101	101	1 1 2 1 1 1		1 .

Vitrectomy technique used for vitreous sampling	Clinically suspected IOL eyes	IOL established by vitreous fluid analysis
25G-TSV (current study)	18 (100)	15 (83.3)
25G-TSV (Yeh et al)	12 (100)	8 (66.7)
20-gauge vitrectomy (Davis et al)	28 (33)	14 (50.0)
20-gauge vitrectomy (Akpek et al study)	26 (100)	10 (38.5)
20-gauge vitrectomy (Priem et al)	21 (53.8)	5 (23.8)
20-gauge vitrectomy (Verbraeken)	28 (100)	6 (21.4)
20-gauge vitrectomy (Wittenberg et al)	71 (25.5)	14 (19.7)
20-gauge vitrectomy (Liu et al)	74 (100)	8 (10.8)
20-gauge vitrectomy (Mruthyunjaya et al)	71 (78.9)	7 (9.9)

25G-TSV: 25-gauge transconjunctival vitrectomy; IOL: Intraocular lymphoma.

non-diagnostic in 3 eyes (16.7%) of 3 patients (25%); two eyes of two patients with nonspecific chronic inflammation and one with a hypocellular vitreous specimen. Cytopathologic examination of vitreous specimens in cases with nonspecific chronic inflammation disclosed the presence of small-sized bland-looking lymphoid cells with no evidence of monoclonality for T- or B-cells on immunocytochemical studies. Only one patient (both eyes in case 3) had a history of CNS involvement. Others did not have a history of CNS disease and did not show any evidence of CNS involvement at their one-year follow-up visit.

DISCUSSION

Our study demonstrated a high diagnostic yield for the vitreous harvested *via* 25G-TSV (Table 2) in suspected cases of IOL (83.3%) compared to the rates reported for 20-gauge vitrectomy (a range of 9.9% to 50.0%) in the literature^[21-27]. Additionally, our results were comparable with those of Yeh *et al* ^[14] that used the same technique for harvesting the vitreous. Our study had several limitations. These included limited number of cases, retrospective nature of the study, and probability of selection bias in our tertiary referral center. Despite the limitations of the current study, our results show

that 25G-TSV is an effective method for harvesting adequate amounts of vitreous in eyes suspected for IOL and can be substituted for 20-gauge vitrectomy in such cases.

Although 25G-TSV was accepted amongst vitreoretinal surgeons as both safe and effective for obtaining vitreous specimens and establishing a diagnosis in cases suspected for IOL, only a few authors have published their experiences with this method ^[12,14]. Yeh et al ^[14] used 25G-TSV in 12 eyes with suspected IOL and confirmed the diagnosis in 8 (66.7%) eyes (Table 2); in his case series cytopathological changes consistent with IOL were found in only 3 eyes (25%), however, the diagnostic yield for IOL was increased to 66.7% when gene arrangement investigations, cytokine studies, and/or flow cytometry were used in addition. In our series, 25G diagnostic-TSV preserved the integrity of the harvested cells and revealed the diagnosis of intraocular lymphoma in the majority of the specimens using cytopathology alone, without the implementation of complementary studies (i.e. genetic studies).

Compared to the 20-gauge vitrectomy that necessitates conjunctival incisions, sclerotomies, and scleral sutures, small-gauge transconjunctival vitrectomy such as the 25G-TSV offers significant reduction of post-operative pain, rapid wound healing and speedy visual recovery ^[17,19,20,28-32]. It can be the preferable method in cases that require diagnostic vitrectomy with less intraocular manipulation^[20].

Although rare events such as bleb formation at the sclerotomy site, transient ocular hypotony during the early post-operative period may be higher in 25G-TSV; no significant increase in rate of severe complications such as endophthalmitis was noted following 25G-TSV when compared to the conventional 20G vitrectomy^[31,35-40]. The risk of other post-operative complications, such as retinal detachment and vitreous hemorrhage, was lower in 25G-TSV compared to the 20-gauge vitrectomy ^[20,32,41]. In the series by Yeh *et al* ^[14], 4 eyes developed transient postoperative hypotony. However, in our series no such complications were seen.

In conclusion, diagnostic vitrectomy using the 25G-TSV is superior to the tradition 20G vitrectomy for obtaining adequate vitreous samples for cytological analysis in suspected cases of IOL, where minimal intraocular manipulation is preferred.

ACKNOWLEDGEMENTS

The authors thank Mrs Kefayat Mohammadi Roshanagh for her assistance in this study.

Conflicts of Interest: Kanavi MR, None; Soheilian M, None; Hosseini SB, None; Azari AA, None. REFERENCES

1 Coupland SE, Heimann H, Bechrakis NE. Primary intraocular lymphoma: a review of the clinical, histopathological and molecular biological features. *Gracfics Arch Clin Exp Ophthalmol* 2004; 242(11): 901–913 2 Chan CC, Rubenstein JL, Coupland SE, Davis JL, Harbour JW, Johnston PB, Cassoux N, Touitou V, Smith JR, Batchelor TT, Pulido JS. Primary Vitreoretinal Lymphoma: A Report from an International Primary Central Nervous System Lymphoma Collaborative Group Symposium. *Oncologist* 2011; 16(11): 1589–1599

3 Coupland SE, Damato B. Understanding intraocular lymphomas. *Clin and Lxp Ophthalmol* 2008; 36(6): 564–578

4 Davis JL. Intraocular lymphoma: a clinical perspective. *Eyc (Lond)* 2013;27(2):153-162

5 Kimura K, Usui Y, Goto H; Japanese Intraocular Lymphoma Study Group. Clinical features and diagnostic significance of the intraocular fluid of 217 patients with intraocular lymphoma. *Jpn J Ophthalmol* 2012;56(4): 383–389

6 Smit RLMJ, Baarsma GS, de Vries J. Classification of 750 consecutive uveitis patients in the Rotterdam Eye Hospital. *Int Opthalmol* 1993;17(2): 71–76

7 Zamiri P, Boyd S, Lightman S. Uveitis in the elderly-is it easy to identify the masquerade? *Br J Ophthalmol* 1997;81(10):827-831

8 Margolis R. Diagnostic vitrectomy for the diagnosis and management of posterior uveitis of unknown etiology. *Curr Opin Ophthalmol* 2008;19(3): 218-224

9 Wakefield D, Zierhut M. Intaocular Lymphoma: More questions than answers. *Ocul Immunol Inflamm* 2009;17(1):6-10

10 Sen HN, Bodaghi B, Hoang PL, Nussenblatt R. Primary Intraocular Lymphoma: Diagnosis and Differential Diagnosis. *Ocul Immunol Inflamm* 2009;17(3):133-141

11 Uy HS, Foster CS. Diagnostic vitrectomy and uveitis. *Int Ophthalmol Clin* 1999;39(1):223-235

12 Kanavi MR, Soheilian M, Bijanzadeh B, Peyman GA. Diagnostic vitrectomy (25-gauge) in a case with intraocular lymphoma masquerading as bilateral granulomatous panuveitis. *Eur J Ophthalmol* 2010;20 (4): 795–798

13 Trikha R, Yeung C, Modjtahedi S, Martin S, Dwyre DM, Telander DG. B-cell lymphoma line (Raji) viability and surface marker expression minimally affected by 20- and 25-gauge vitrectomy systems analyzed by flow cytometry. *Retina* 2010;30(9):1505-1510

14 Yeh S, Weichel ED, Faia LJ, Albini TA, Wroblewski KK, Stetler-Stevenson M, Ruiz P, Sen HN, Chan CC, Nussenblatt RB. 25-Gauge transconjunctival sutureless vitrectomy for the diagnosis of intraocular lymphoma. *Br.J.Ophthalmol* 2010;94(5):633-638

15 Margolis R, Brasil OFM, Lowder CY, Singh RP, Kaiser PK, Smith SD, Perez VL, Sonnie C, Sears JE. Vitrectomy for diagnosis and management of uveitis of unknown cause. *Ophthalmology* 2007;114(10):1893–1897

16 Fabian ID, Moisseiev J. Sutureless vitrectomy: evolution and current practices. *Br J Ophthalmol* 2011;95(3):318-324

17 Fujii GY, de Juan E, Humayun MS, Pieramici DJ, Chang TS, Awh C, Ng E, Barnes A, Wu SL, Sommerville DN. A new 25-gauge instrument system for transconjunctival sutureless vitrectomy surgery. *Ophthalmology* 2002; 109(10):1807–1812

18 Eckardt CM. Transconjunctival sutureless 23-gauge vitrectomy. *Retina* 2005;25(2):208-211

19 Williams GA. 25-, 23-, or 20-gauge instrumentation for vitreous surgery? *Eye (Lond)* 2008;22(10):1263-1266

20 Kellner L, Wimpissinger B, Stolba U, Brannath W, Binder S. 25-gauge vs 20-gauge system for pars plana vitrectomy: a prospective randomised clinical trial. *Br.J.Ophthalmol* 2007;91(7):945-948

21 Mruthyunjaya P, Jumper JM, McCallum R, Patel DJ, Cox TA, Jaffe GJ. Diagnostic yield of vitrectomy in eyes with suspected posterior segment

Int J Ophthalmol, Vol. 7, No. 3, Jun.18, 2014 www. IJO. cn Tel:8629-82245172 8629-82210956 Email:ijopress@163.com

infection or malignancy. Ophthalmology 2002;109(6):1123-1129

22 Liu K, Klintworth GK, Dodd LG. Cytologic findings in vitreous fluids. Analysis of 74 specimens. *Acta Cytol* 1999;43(2):201–206

23 Wittenberg LA, Maberley DA, Ma PE, Wade NK, Gill H, White VA. Contribution of vitreous cytology to final clinical diagnosis: Fifteen-year review of vitreous cytology specimens from one institution. *Ophthalmology* 2008;115(11):1944-1950

24 Verbraeken H. Diagnostic vitrectomy and chronic uveitis. *Graeles Arch Clin Exp Ophthalmol* 1996;234 Suppl 1:S2-7

25 Priem H, Verbraeken H, de Laey JJ. Diagnostic problems in chronic vitreous inflammation. *Graefes Arch Clin Exp Ophthalmol* 1993;231 (8): 453-456

26 Akpek EK, Ahmed I, Hochberg FH, Soheilian M, Dryja TP, Jakobiec FA, Foster CS. Intraocular-central nervous system lymphoma: clinical features, diagnosis, and outcomes. *Ophthalmology* 1999;106(9):1805–1810 27 Davis JL, Miller DM, Ruiz P. Diagnostic testing of vitrectomy specimens. *Am J Ophthalmol* 2005;140(5):822–829

28 O'Malley C, Heintz RM Sr. Vitrectomy with an alternative instrument system. *Ann Ophthalmol* 1975;7(4):585-588, 591-594

29 Fujii GY, De Juan E Jr, Humayun MS, Chang TS, Pieramici DJ, Barnes A, Kent D. Initial experience using the transconjunctival sutureless vitrectomy system for vitreoretinal surgery. *Ophthalmology* 2002;109(10): 1814–1820

30 Ibarra MS, Hermel M, Prenner JL, Hassan TS. Longer-term outcomes of transconjunctival sutureless 25-gauge vitrectomy. *Am J Ophthalmol* 2005; 139(5):831-836

31 Yanyali A, Celik E, Horozoglu F, Oner S, Nohutcu AF. 25-Gauge transconjunctival sutureless pars plana vitrectomy. *Eur J Ophthalmol* 2006;16(1):141-147

32 Ghoraba HH, Elgouhary SM, Ellakwa AF. Different techniques of transconjunctival cannulated vitrectomy versus conventional

non-cannulated vitrectomy in various vitreoretinal disorders. *Clin Ophthalmol* 2013;7:1859-1865

33 Rizzo S, Genovesi-Ebert F, Murri S, Belting C, Vento A, Cresti F, Manca ML. 25-gauge, sutureless vitrectomy and standard 20-gauge pars plana vitrectomy in idiopathic epiretinal membrane surgery: a comparative pilot study. *Graefes Arch Clin Exp Ophthalmol* 2006;244(4):472-479

34 Wickham L, Bunce C, Kwan AS, Bainbridge J, Aylward GW. A pilot randomised controlled trial comparing the post-operative pain experience following vitrectomy with a 20-gauge system and the 25-gauge transconjunctival system. *Br.J.Ophthalmol* 2010;94(1):36-40

35 Lakhanpal RR, Humayun MS, de Juan E Jr, Lim JI, Chong LP, Chang TS, Javaheri M, Fujii GY, Barnes AC, Alexandrou TJ. Outcomes of 140 consecutive cases of 25-gauge transconjunctival surgery for posterior segment disease. *Ophthalmology* 2005;112(5):817-824

36 Yoon YH, Kim DS, Kim JG, Hwang JU. Sutureless vitreoretinal surgery using a new 25-gauge transconjunctival system. *Ophthalmic Surg Lasers Imaging* 2006;37(1):12-19

37 Liu DT, Chan CK, Fan DS, Lam SW, Lam DS, Chan WM. Choroidal folds after 25 gauge transconjunctival sutureless vitrectomy. *Eye (Lond)* 2005;19(7):825-827

38 Sommerville DN, Hainsworth DP. Bacterial endophthalmitis following
25-gauge transconjunctival sutureless vitrectomy. *Clin Ophthalmol* 2008;2 (4):935-936

39 Acar N, Unver YB, Altan T, Kapran Z. Acute endophthalmitis after 25-gauge sutureless vitrectomy. *Int Ophthalmol* 2007;27(6):361-363

40 Taylor SR, Aylward GW. Endophthalmitis following 25-gauge vitrectomy. *Eye (Lond)* 2005;19(11):1228-1229

41 Scott IU, Flynn HW Jr, Acar N, Dev S, Shaikh S, Mittra RA, Arevalo JF, Kychenthal A, Kunselman A. Incidence of endophthalmitis after 20-gauge *vs* 23-gauge *vs* 25-gauge pars plana vitrectomy. *Graefes Arch Clin Exp Ophthalmol* 2011;249(3):377-380