• Investigation •

# Clinical features and treatment outcomes of intraocular lymphoma: a single-center experience in China

Yu Di<sup>1</sup>, Hai-Yan Xu<sup>1</sup>, Jun-Jie Ye<sup>1</sup>, Meng-Da Li<sup>2</sup>

<sup>1</sup>Department of Ophthalmology, Peking Union Medical College Hospital, Chinese Academy of Medical Sciences, Beijing 100730, China

<sup>2</sup>Department of Ophthalmology, Beijing Tsinghua Changgung Hospital, School of Clinical Medicine, Tsinghua University, Beijing 102218, China

Co-first authors: Yu Di and Hai-Yan Xu

**Correspondence to:** Jun-Jie Ye. Department of Ophthalmology, Peking Union Medical College Hospital, Chinese Academy of Medical Sciences, Beijing 100730, China. yejunjie\_xh@163.com

Received: 2020-05-21 Accepted: 2020-09-07

### Abstract

• AIM: To investigate the clinical manifestations, diagnostic approaches, treatments, and outcomes of intraocular lymphoma.

• **METHODS:** In this retrospective study, 16 patients (28 eyes) with intraocular lymphoma were recruited in the Department of Ophthalmology, Peking Union Medical College Hospital, from 2004 to 2019. All patients underwent comprehensive ophthalmic examinations. Vitreous specimens of 13 patients were sent for cytopathology examination and other adjunctive diagnostic procedures. Three patients were diagnosed with intraocular lymphoma according to analysis of the histopathological results of systemic lymphoma by one clinician. Twenty-three eyes were treated with intravitreal administration of methotrexate, 4 eyes could not receive ocular treatment due to life-threatening lymphoma, and 1 eye did not require ocular treatment because the fundus lesions regressed after systematic chemotherapy.

• **RESULTS:** In 28 eyes, 25 eyes were diagnosed with vitreoretinal lymphoma, and 3 eyes were diagnosed with ciliary body lymphoma, all of which were non-Hodgkin diffuse large B cell lymphomas. The final visual acuity improved in 15 eyes (54%), remained unchanged in 5 eyes (18%), and decreased in 8 eyes (29%). Anterior segment inflammation disappeared or reduced in 8 and 5 eyes, respectively; and 15 eyes had no anterior segment reaction. Twenty eyes had mild vitreous opacity, 1 eye had mild vitritis, and 7 eyes had pars plana vitrectomy combined

with silicone oil tamponade. Fundus lesions disappeared in 9 eyes and were relieved in 5 eyes; 4 eyes showed no changes, and the remaining 10 eyes' fundus were normal.

• **CONCLUSION:** The clinical manifestations of intraocular lymphoma are diverse, and the misdiagnosis rate is high. Cytopathological analysis of vitreous is one of the gold standards for the diagnosis. Immunohistochemistry, gene rearrangement and flow cytometric immunophenotypic analysis can improve the diagnostic rate. Ocular chemotherapy or radiotherapy regimens may preserve visual acuity, and a multidisciplinary team can provide individualized treatment for the patients.

• **KEYWORDS:** intraocular lymphoma; diagnostic vitrectomy; pathological examination; immunohistochemistry; gene rearrangement; flow cytometric immunophenotype

### DOI:10.18240/ijo.2021.04.15

**Citation:** Di Y, Xu HY, Ye JJ, Li MD. Clinical features and treatment outcomes of intraocular lymphoma: a single-center experience in China. *Int J Ophthalmol* 2021;14(4):574-581

### INTRODUCTION

ntraocular lymphoma is a rare lymphocytic malignancy that is mainly derived from B cells, and intraocular lymphoma has been estimated to represent 1.86% of ocular malignant tumors<sup>[1]</sup>. Intraocular lymphoma contains two main distinct forms: primary intraocular lymphoma (PIOL) is considered to be one of most common forms of intraocular lymphoma and a subtype of primary central nervous system lymphoma (PCNSL). Alternatively, intraocular lymphoma can originate from systemic lymphomas by metastasizing to the eye, which is known as secondary intraocular lymphoma (SIOL). Intraocular lymphoma is a typical representative of masquerade syndrome. It is easy to misdiagnose intraocular lymphoma as chronic uveitis, retinal vasculitis and scleritis, and the general survival after diagnosis is only 3-5y<sup>[2]</sup>. Therefore, early diagnosis and treatment are extremely important. At present, many cases of intraocular lymphoma are reported worldwide, but there are few systematic case summaries<sup>[3-5]</sup>. The present study analyzed the clinical data of a group of patients with intraocular lymphoma and summarized their clinical features,

### SUBJECTS AND METHODS

**Ethical Approval** The study followed the tenets of the Declaration of Helsinki and was approved by the Institutional Review Board/Ethics Committee of Peking Union Medical College Hospital. This study was exempt from obtaining informed consent as it was a retrospective study and data analyses were performed anonymously.

**Patients** This study was retrospective in nature. Sixteen consecutive patients (28 eyes) with intraocular lymphoma were recruited at Peking Union Medical College (PUMC) Hospital, Department of Ophthalmology, between January 2004 and July 2019. Among them, 14 patients (24/28 eyes, 85.71%) had been misdiagnosed as uveitis, acute retinal necrosis, and retinal vasculitis.

**Clinical Examinations** All patients underwent complete ophthalmic examinations, including measurement of best corrected visual acuity (BCVA) with a Snellen chart, intraocular pressure (IOP) evaluations by noncontact tonometry, anterior segment slit-lamp examination, fundus examination, ocular ultrasound, color fundus photography, fluorescein angiography, and optical coherence tomography (OCT). In addition, ultrasound biomicroscopy (UBM) was performed in patients with suspected ciliary body lymphoma, and brain magnetic resonance imaging (MRI) was performed to check whether the central nervous system (CNS) was involved.

Thirteen eyes (10 patients, bilateral, selected one eye; 3 patients unilateral) underwent diagnostic vitrectomy, and vitreous specimens were sent to the Peking Union Medical College Hospital Laboratory Department for cytopathology examination, immunohistochemistry, gene rearrangement and flow cytometric immunophenotypic analysis. Ten eyes (10 patients) were diagnosed as intraocular lymphoma by the results of cytopathology examinations in the fellow eyes. Five eyes (3 patients) were diagnosed as intraocular lymphoma according to analysis of the histopathological results of systemic lymphoma by one clinician [two patients had central nervous system lymphoma].

**Treatment** Twenty-three eyes were treated with intravitreal administration of methotrexate (MTX). Two patients (4 eyes) could not receive ocular treatment due to life-threatening lymphoma of the CNS. There was no need for ocular treatment for one patient (1 eye) because the fundus lesions regressed after systematic chemotherapy. In addition, nine patients received chemotherapy, and two patients received chemotherapy.

Statistical Analysis Statistical analyses were conducted

using SPSS statistical software version 23.0 (IBM, Armonk, NY, USA). BCVA values were converted to logarithm of the minimum angle of resolution (logMAR) equivalents. All data are presented as the mean±standard deviation (SD). A paired *t*-test was used to compare visual acuity between the presenting state and the final follow-up state. The differences in data are reported with 95% confidence intervals (CIs). A two-tailed *P* value ≤0.05 was considered statistically significant for all analyses.

### RESULTS

**Patient Characteristics** Sixteen patients (28 eyes) with intraocular lymphoma were included in the study. Of these patients, 7 were male (12 eyes), and 9 were female (16 eyes). Their mean age was  $55.38\pm10.10y$  (range, 30-67y). Intraocular lymphoma was unilateral in four patients (25%) and bilateral in twelve (75%) patients. The mean diagnostic time and mean follow-up time were  $10.06\pm19.84mo$  (range, 1-84mo) and  $15.19\pm17.29mo$  (range, 0.5-60mo), respectively. Eleven patients presented with PIOL, of which eight patients subsequently developed CNSL. Three patients developed intraocular lymphoma subsequent to the diagnosis of systemic lymphoma. The organs affected included the paranasal sinuses, breasts and lymph nodes. In addition, two patients had PCNSL. Twenty-five eyes had vitreoretinal lymphoma, and three eyes had ciliary lymphoma.

**Ocular Clinical Findings** Among twenty-eight eyes, 15 eyes had blurred vision, 2 eyes had floaters, 7 eyes had blurred vision accompanied by floaters, 2 eyes had blurred vision accompanied by redness and pain, and 2 eyes had no symptoms. The initial BCVA were as follows: no light perception (NLP), 2 eyes; light perception (LP), 4 eyes; hand movement (HM), 1 eye; 20/2000 to 20/63, 11 eyes; 20/50 to 20/32, 3 eyes; and 20/25 to 20/20, 7 eyes. The initial mean BCVA was 1.03±0.19 logMAR. The initial IOP values were as follows: 10 to 21 mm Hg (1 mm Hg=0.133 kPa), 22 eyes; and 34 to 49 mm Hg, 6 eyes. In the anterior segment of the eyes, 13 eyes were found to have anterior chamber cells and keratic precipitate (KP): 5 eyes had mutton-fat KP (Figure 1A), 1 eye had medium sized KP, 6 eyes had small gravish KP, and 1 eye had dust-like KP. In addition, 2 eyes had pseudohypopyon. Additionally, 4 eyes had iris posterior synechia, 2 eyes had iris posterior synechia and neovascularization, and 2 eyes had iris thickening with nodular areas of infiltration. Manifestations in the posterior segment of the eyes included vitritis in 18 eyes, vitreous hemorrhage in 2 eyes (Figure 1B, 1C), pars plana vitrectomy (PPV) combined with silicone oil tamponade in 2 eyes, and mild vitreous opacity in 6 eyes. Seventeen eyes had vellow-white subretinal lesions, of which 1 eye had retinal hemorrhage (Figure 1C-1E), 1 eye had white sheath of retinal blood vessels, 1 eye had optic disc edema with a white sheath

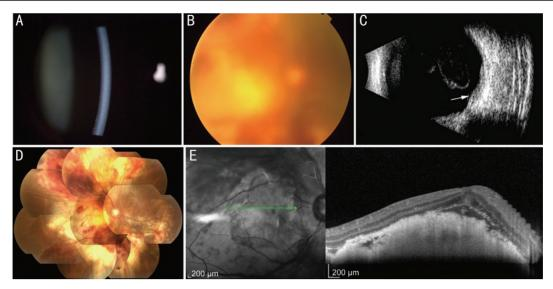

**Figure 1 The right eye of a 38-year-old male with PIOL (Patient 11)** A: Anterior segment photography showed mild anterior chamber inflammation with small mutton-fat keratic precipitates; B: Fundus photography revealed vitreous hemorrhage and a blurred fundus before surgery; C: B-scan ultrasound revealed vitreous opacity and subretinal lesions (white arrow); D: Fundus photography revealed yellow-white lesions with massive preretinal hemorrhage in the posterior pole after vitrectomy; E: OCT showed multiple hyperreflective signals in the inner retina and subretinal hyperreflective infiltration.

of retinal blood vessels and retinal detachment, and 4 eyes had retinal hemorrhage and detachment. In addition, 1 eye had a "leopard spot" fundus, and 10 eyes had a normal fundus (Table 1). Laboratory Examinations Vitreous samples of 13 eyes (13 patients) underwent cytopathologic analysis, and atypical lymphoid cells were observed in 11 eyes (11 patients), of which 3 eyes were subjected to immunohistochemistry and gene rearrangement analyses, 1 eye was subjected to immunohistochemistry and flow cytometric immunophenotypic analyses, and 7 eyes were subjected to gene rearrangement and flow cytometric immunophenotypic analyses. The pathological type for all eyes was confirmed as non-Hodgkin diffuse large B cell lymphoma. According to the results of the gene rearrangement and flow cytometric immunophenotypic analyses, the pathological type of 2 eyes with no tumor cells in vitreous samples was non-Hodgkin diffuse large B cell lymphoma. Furthermore, 10 eyes were diagnosed as intraocular lymphoma based on the cytopathological results of fellow eyes. In addition, 4 eyes (2 patients) and 1 eye (1 patient) were diagnosed as having non-Hodgkin diffuse large B cell lymphoma according to the histopathological results of brain and paranasal sinus tissues, respectively (Table 2).

**Follow-up** The final BCVA were as follows: 20/25 to 20/20, 4 eyes; 20/50 to 20/32, 6 eyes; 20/2000 to 20/63, 9 eyes; count finger (CF), 1 eye; HM, 3 eyes; LP, 4 eyes; and NLP, 1 eye. The final mean BCVA was  $1.00\pm0.19$  logMAR (*P*=0.980). Compared with the initial BCVA (*P*=0.980), visual acuity improved in 15 eyes (54%), remained unchanged in 5 eyes (18%) and decreased in 8 eyes (29%). The final IOP values were as follows: 9 to 21 mm Hg, 24 eyes; and 30 to 51 mm Hg, 4

576

eyes. Anterior segment inflammation disappeared in 8 eyes and was reduced in 5 eyes, of which pseudohypopyon disappeared in 2 eyes. Iris nodular infiltration disappeared in 2 eyes. The posterior segment manifestations of the eyes included mild vitreous opacity in 20 eyes, mild vitritis in 1 eye, and PPV combined with silicone oil tamponade in 7 eyes. Fundus lesions disappeared in 9 eyes and were relieved in 6 eyes; 3 eyes showed no changes, and the remaining 10 eyes' fundus were normal (Table 3).

### DISCUSSION

In recent years, with the rapid development of diagnostic technology and the in-depth understanding of intraocular lymphoma, the diagnostic rate has increased significantly. The incidence of intraocular lymphoma in ocular diseases has been reported in Japan to be approximately 21 per 100 000<sup>[6]</sup>, and the incidence in the United States has increased more than threefold in the past 15y<sup>[7]</sup>. Intraocular lymphoma typically affects seniors aged 50-60 years old, and it has also been reported that the age of onset could be 15-85 years old, with most patients being female. Intraocular lymphomas are bilateral in approximately 60%-90% of patients but are often asymmetrical at presentation, to the extent that the disease may seem unilateral. In this study, the mean age of onset was 55.38±10.10y, and 56.25% (9/16) of patients were female, 75% (12/16) of patients had bilateral disease, and 66.7% (8/12) of patients with PIOL developed CNSL during diagnosis and treatment.

Intraocular lymphoma can be divided into vitreoretinal lymphoma and uveal lymphoma. Intraocular lymphoma secondary to PCNSL and SIOL are usually confined to the

Case (	Gender	Age	Eye affected	VA	(mm Hg)	) Anterior segment reaction	Vitritis	Fundus	Ocular therapy	therapy
-	н	60	OS	20/40	15		+		Diagnostic PPV+MTX intravitreal injection	Chemotherapy
5	щ	56	OD	20/200	14	Small grayish KP, Tyn(+), cell(+)	+	Yellow-white subretinal lesions	PPV+MTX intravitreal injection	Chemotherapy +radiotherapy
			SO	20/200	15	Small grayish KP, Tyn(+), cell(+)	+	·	Diagnostic PPV+MTX intravitreal injection	• ]
3	М	63	OD	20/200	16	·	+	Yellow-white subretinal lesions with optic disc edema, white sheath of retinal blood vessels and retinal detachment	MTX intravitreal injection+ diagnostic PPV+SO	Chemotherapy
4	М	30	OS	20/200	34	Mutton-fat KP, Tyn(+), cell(+)	Vitreous hemorrhage	Yellow-white subretinal lesions	Diagnostic PPV+MTX intravitreal injection+radiotherapy	Chemotherapy +radiotherapy
5	ц	65	OD	20/1000	18	Dust like KP, Tyn(+), cell(+)	+	Yellow-white subretinal lesions	Diagnostic PPV+MTX intravitreal injection	
			OS	20/32	18		+	·	MTX intravitreal injection	
9	Ц	49	OD	LP	49	Media size KP, Tyn(+), cell(+)	+	·	Diagnostic PPV+MTX intravitreal injection	·
			OS	20/32	13		+	T	MTX intravitreal injection	
7	М	99	OD	20/25	14	ı	+	Yellow-white subretinal lesions and retinal hemorrhage	MTX intravitreal injection	Chemotherapy
			OS	LP	17	Small gravish KP, Tyn(+), cell(+)	+	Yellow-white subretinal lesions	MTX intravitreal injection+diagnostic PPV	
8	M	67	OD	NLP	34	Iris posterior synechia and NV	+	Yellow-white subretinal lesions with retinal hemorrhage and detachment	MTX intravitreal injection+ diagnostic +SO+cvclocrvotherapy	Chemotherapy
			OS	20/50	16			Yellow-white subretinal lesions	MTX intravitreal injection	
6	ц	53	OD	20/20	16	·	+	Yellow-white subretinal lesions	MTX intravitreal injection	Chemotherapy
			OS	20/100	17	Small grayish KP, Tyn(+), cell(+)	+	Yellow-white subretinal lesions with white sheath of retinal blood vessels	Diagnostic PPV+MTX intravitreal injection	
10	ц	58	OD	20/20	14	ı	+	Yellow-white subretinal lesions	MTX intravitreal injection	Chemotherapy
			OS	20/25	17	ı	+	Yellow-white subretinal lesions	MTX intravitreal injection+ diagnostic PPV	
11	М	38	OD	20/2000	16	Mutton-fat KP, Tyn(+), cell(+++)	Vitreous hemorrhage	Yellow-white subretinal lesions with retinal hemorrhage and detachment	MTX intrav	ı
			SO	20/25	21	Mutton-fat KP, Tyn(+), cell(++)			PPV+MTX intravitreal injection	
12	ц	61	OD	LP	32	Iris posterior synechia and NV	Silicone oil tamponade			Chemotherapy
			OS	ΜH	21	Small grayish KP, Tyn(+), cell(+)	Silicone oil tamponade	Yellow-white subretinal lesions	1	
13	Μ	65	OD	20/40	20		·	Yellow-white subretinal lesions with retinal hemorrhage and	PPV+SO	ı
			OS	NLP	20	Small grayish KP, Tyn(+), cell(+)	+	Yellow-white subretinal lesions with retinal hemorrhage and detachment	DPV+SO	
14	ц	46	OD	20/80	11.3		+	"Leopard spot" fundus	Diagnostic PPV+MTX intravitreal injection	Chemotherapy
			SO	20/25	10.5	·	+		MTX intravitreal injection	
15	М	54	OD	20/100	42	Small grayish KP, Tyn(+), cell(+++), pseudohypopyon			MTX intravitreal injection	Chemotherapy
			OS	20/200	45	Small grayish KP, Tyn(+), cell(+++), pseudohypopyon	ı	T	Diagnostic PPV+MTX intravitreal injection	
16	ш	55	OS	LP	19.3	ı		Yellow-white subretinal lesions	ı	Chemotherapy

## Int J Ophthalmol, Vol. 14, No. 4, Apr.18, 2021 www.ijo.cn Tel: 8629-82245172 8629-82210956 Email: ijopress@163.com

Table (	Table 2 Diagnostic methods of intraocular lymphoma	ntraocular lymphoma						
		Diagnos	Diagnostic methods		Intraocular lymphoma	Time to	Systematic	Systematic lymphoma
Case	Cytopathology	Immunohistochemistry	Gene rearrangement	Cytometric immunophenotypic analysis	(pathologic type)	diagnosis (mo)	Location	Pathologic type
1	Atypical lymphoid cells	CD20-, CD3-		CD38+, CD19+, CD20+, HLA-DR+	DLBCL	84	CNS	DLBCL
2	Atypical lymphoid cells	ı	IgH+, IgK+	I	DLBCL	9	CNS	DLBCL
б	Atypical lymphoid cells	ı	IgH+, IgK+, TCR $\gamma$ +, TCR $\beta$ +	I	DLBCL	С	CNS	
4	Atypical lymphoid cells	ı	IgH+, IgK+	ı	DLBCL	С	CNS	·
5	Atypical lymphoid cells	CD20+, CD79a+, Ki-67 (index 40%)	IgH+, IgK+	ı	DLBCL	9		ı
9	Atypical lymphoid cells	CD20+, CD79α+, Ki-67 (index 40%)	IgH-, IgK-	ı	DLBCL	С		
7	Atypical lymphoid cells	ı	IgH+, TCR $\alpha$ +, TCR $\beta$ +	CD19+, CD22+, CD+25, CD57+, slgM	DLBCL	7	CNS	DLBCL
8	Atypical lymphoid cells	CD20+, CD3+, Ki-67 (index 30%)	IgH-, IgK-	I	DLBCL	2		
6	No atypical lymphoid cells	ı	IgH+, IgK+, TCR $\gamma$ +, TCR $\beta$ +	CD19+, CD20+, CD+22, sIgM	DLBCL	5	CNS	DLBCL
10	Atypical lymphoid cells	ı	IgH+, IgK+	ı	DLBCL	2	CNS	
11	No atypical lymphoid cells	ı	IgK+	CD19+, CD20+, CD+22	DLBCL	25		
12		ı		I		С	CNS	DLBCL
13		,		ı		С	CNS	DLBCL
14	Atypical lymphoid cells	ı	IgH-, IgK-	I	DLBCL	1	Breast	DLBCL
15	Atypical lymphoid cells	ı	IgH+, IgK+	ı	DLBCL	б	Lymph node	DLBCL
16		ı	ı	ı		С	Paranal sinus	DLBCL
DLBC	L: Diffuse large B cell lym	DLBCL: Diffuse large B cell lymphoma; CNS: Central nervous lymphoma.	oma.					

vitreoretinal and choroid, respectively. However, predominant involvement of the retina and vitreous without uveal infiltration in patients with systemic lymphoma is extremely rare<sup>[8-9]</sup>. Salomão et al<sup>[10]</sup> reviewed the clinical data of 13 patients with intraocular lymphoma, among whom 3 patients had systemic lymphoma involving the vitreous and retina, and the ocular manifestations were similar to those of primary vitreoretinal lymphoma. In this study, patient 15 developed intraocular lymphoma after the diagnosis of breast lymphoma. The ocular manifestations included vitritis in both eyes and a "leopard spot" fundus in the right eye, but the bilateral choroid was not involved. Furthermore, patient 1 was diagnosed with PCNSL, but UBM revealed lesions that grew over the pars plana of the ciliary body. Therefore, it is important for patients with a diagnosis of vitreoretinal lymphoma to undergo systemic evaluation in addition to CNS evaluation. Moreover, examinations of other ocular tissues in addition to the vitreous and retina cannot be ignored in patients with PCNSL.

The clinical manifestations of intraocular lymphoma are diverse due to the different involved sites. Blurred vision, floaters or both are the most commonly reported symptoms. However, at early stages of the disease, patients may not complain of any symptoms. In our study, 24 eyes (86%) had blurred vision, floaters, or a combination of both; 2 eyes had redness and pain due to secondary glaucoma, and 2 eyes had no symptoms. It was noted in a previous report that upon slit-lamp examination, anterior segment inflammation was typically absent or minimal<sup>[11]</sup>. However, Abu Samra et al<sup>[12]</sup> proposed that anterior reaction and pseudohyphema may be present, especially in patients with SIOL. In this study, 14 eyes (50%) had anterior segment inflammation, and 2 of them presented with a pseudohypopyon in the inferior angle due to SIOL. The typical presence of vitritis on posterior segment examination is large clumps or sheets of cells on vitreous strands. Other common findings include the presence of multiple creamy lesions that are deep in the retina or the retinal pigment epithelium<sup>[13]</sup>. Twenty-one eves (75%) had vitritis. and 17 eyes (61%) had yellow-white creamy subretinal lesions in our study. Additionally, some of the atypical findings that have been previously reported include hemorrhagic retinal vasculitis, optic disc edema, and choroidal detachment<sup>[8]</sup>. In our case series, atypical findings included 4 eyes with retinal hemorrhage and retinal detachment, 1 eye with retinal hemorrhage, 1 eye with retinal vasculitis, and 1 eye with retinal vasculitis, optic disc edema and retinal detachment. During the follow-up, 5 eyes (4 patients) had silicone oil tamponade due to the retinal detachment and 2 eyes (1 patient) had silicone oil tamponade before visiting our hospital.

The identification of lymphoma cells is considered the gold standard for the diagnosis of intraocular lymphoma. Velez

Case	Eye affected	Follow-up time (mo)	VA	IOP (mm Hg)	Anterior segment reaction	Vitritis	Fundus
1	OS	16	20/32	18	-	-	-
2	OD	54	20/40	15	-	-	-
	OS		20/40	13	-	-	-
3	OD	18	CF	13	-	Silicone oil tamponade	-
4	OS	10	20/100	13	-	-	-
5	OD	24	20/500	23	Dust like KP, $Tyn(\pm)$ , $cell(\pm)$	-	-
	OS		20/40	15	-	±	-
6	OD	9	HM	51	-	-	-
	OS		20/200	18	-	-	-
7	OD	60	20/20	13	-	-	Yellow-white subretinal lesions
	OS		HM	14	-	-	Yellow-white subretinal lesions
8	OD	21	LP	11	Iris posterior synechia and NV	Silicone oil tamponade	-
	OS		20/80	11	-	-	-
9	OD	9	20/32	17	-	-	Mild yellow-white subretinal lesions
	OS		20/100	19	-	-	Mild yellow-white subretinal lesions
10	OD	4	20/20	16	-	-	-
	OS		20/25	17	-	-	-
11	OD	4	LP	10	Mutton-fat KP, Tyn(+), cell(+)	Silicone oil tamponade	Yellow-white subretinal lesions
	OS		20/80	33	Mutton-fat KP, Tyn(+), cell(+)	-	-
12	OD	5	LP	30	Iris posterior synechia and NV	Silicone oil tamponade	-
	OS		HM	21	-	Silicone oil tamponade	Yellow-white subretinal lesions
13	OD	0.5	NLP	30	-	Silicone oil tamponade	Yellow-white subretinal lesions
	OS		LP	11	-	Silicone oil tamponade	Yellow-white subretinal lesions
14	OD	2	20/40	9	-	-	"Leopard spot" fundus
	OS		20/32	12	-	-	-
15	OD	0.5	20/63	13	Small grayish KP, Tyn(+), cell(++)	-	-
	OS		20/100	19	Small grayish KP, Tyn(+), cell(++)	-	-
16	OS	6	20/200	19.3	-	-	-

Table 3 The follow-up time and final ocular findings

OS: Left eye; OD: Right eye; VA: Visual acuity; NLP: No light perception; LP: Light perception; HM: Hand movement; CF: Count finger; IOP: Intraocular pressure; KP: Keratic precipitate; Tyn: Tyndall; NV: Neovascularization.

et  $al^{[14]}$  proposed that the presence of tumor cells in anterior uveal structures makes it possible to achieve a diagnosis of intraocular lymphoma through less invasive measures. However, aqueous samples are frequently nonconfirmatory due to the scant cellularity of the sample<sup>[12,15]</sup>. Diagnostic vitrectomy has several advantages, including improved vision by clearance of vitreous debris and maximizing the sample size. In our study, 13 eyes underwent diagnostic vitrectomy, and the vitreous was positive for malignant cells in 11 eyes (84.6%). Furthermore, immunohistochemistry, gene rearrangement and flow cytometric immunophenotypic analyses can not only clarify the pathological type of intraocular lymphoma but also improve its diagnosis rate. Venkatesh et al<sup>[16]</sup> proposed that immunocytology increased the rate of diagnosis from 30% (using cytology alone) to 70%. Suigita *et al*<sup>[17]</sup> reported that the sensitivity and specificity of</sup>molecular examination (IgH gene rearrangement by PCR)

for the diagnosis of intraocular lymphoma were 96% and 100%, respectively. In our study, tumor cells were not found by cytopathology examination in patients 8 and 11. However, combined with immunohistochemistry, gene rearrangement and flow cytometric immunophenotypic analyses confirmed non-Hodgkin diffuse large B cell lymphoma. Besides that, we did not perform a retinal or choroidal tissue biopsy because the diagnosis could be made from the above examination results and the patients' medical history.

Due to the rarity of intraocular lymphoma, standard and optimal therapy has not been defined, and although intraocular lymphoma cells are highly radiosensitive and chemosensitive, the overall survival rate is still quite low. Intravitreal injection of MTX was found to be effective in inducing clinical remission of intraocular lymphoma, and Frenkel *et al*<sup>[18]</sup> proposed that it can be used as a first-line treatment for intraocular lymphoma. In our study, 23 eyes (82.1%) received intravitreal

administration of MTX, of which 16 eyes had improved or unchanged visual acuity. The International Primary CNS Collaborative Group (IPCG) recommended guidelines to treat PIOL patients without CNS or systemic involvement: a) If only one eye is involved, local therapy is used. b) f both eyes are involved, there is still a preference toward local therapy, although systematic treatment should not be excluded<sup>[19]</sup>. However, Riemens *et al*<sup>[20]</sup> proposed that the use of systematic chemotherapy was not proven to prevent CNSL and was associated with more severe adverse effects than local treatment for patients with isolated primary vitreo retinal lymphoma. In this study, 10 patients developed CNSL, and they were referred to the hematology department and radiotherapy department for chemotherapy or combined radiotherapy. Among them, eight patients had a good prognosis, and two patients had advanced disease because their tumor involved the CNS.

The present study has several limitations. The small sample size and retrospective nature are the major limitations of our study and may have contributed to the low morbidity rate. Another limitation is that chorioretinal biopsies should be performed if vitreous samples fail to provide diagnostic tissue. This type of examination increases the reliability for diagnosing and excluding intraocular lymphoma involving the retina or choroid. However, due to permanent defects in biopsied nerves and irreversible visual impairment, we did not perform this examination.

In conclusion, the clinical manifestations of intraocular lymphoma are diverse, and the misdiagnosis rate is high. Cytopathological analysis of vitreous should be considered to improve the diagnostic rated, which is one of gold standards for the diagnosis of intraocular lymphoma. In addition, immunohistochemistry, gene rearrangement and flow cytometric immunophenotypic analyses can improve the diagnostic rate. Furthermore, ocular chemotherapy or radiotherapy regimens might preserve visual acuity, and a multidisciplinary team (MDT) provides patients with intraocular lymphoma with individualized treatment.

#### ACKNOWLEDGEMENTS

Authors' contributions: Di Y and Xu HY carried out the entire procedure including the collection of medical records, statistical analysis, drafting the manuscript and manuscript revision. Ye JJ conceived of the study, coordinated and participated in the entire process of drafting and revised the manuscript. Li MD contributed to manuscript revision. All authors read and approved the final manuscript.

### Conflicts of Interest: Di Y, None; Xu HY, None; Ye JJ, None; Li MD, None.

### REFERENCES

1 Tang LJ, Gu CL, Zhang P. Intraocular lymphoma. *Int J Ophthalmol* 2017;10(8):1301-1307.

- 2 Mochizuki M, Singh AD. Epidemiology and clinical features of intraocular lymphoma. *Ocul Immunol Inflamm* 2009;17(2):69-72.
- 3 Tan SZ, Steeples LR, Chhabra R, Jones NP. An unusual case report of primary vitreoretinal lymphoma. *BMC Ophthalmol* 2018;18 (suppl 1):223.
- 4 Li MD, Xu HY, Ye JJ, Zhao C. A case of primary vitreous retinal lymphoma. *Chin Med J* 2018;131(1):113-114.
- 5 Sood AB, Yeh S, Mendoza P, Grossniklaus HE. Histopathologic diagnosis of atypical primary vitreoretinal lymphoma following enucleation. *Ocul Oncol Pathol* 2016;2(4):242-245.
- 6 Goto H, Mochizuki M, Yamaki K, Kotake S, Usui M, Ohno S. Epidemiological survey of intraocular inflammation in Japan. Jpn J Ophthalmol 2007;51(1):41-44.
- 7 Davis JL. Intraocular lymphoma: a clinical perspective. *Eye (Lond)* 2013;27(2):153-162.
- 8 Coupland SE, Damato B. Understanding intraocular lymphomas. *Clin Exp Ophthalmol* 2008;36(6):564-578.
- 9 Schabet M. Epidemiology of primary CNS lymphoma. *J Neuroopcol* 1999;43(3):199-201.
- 10 Salomão DR, Pulido JS, Johnston PB, Canal-Fontcuberta I, Feldman AL. Vitreoretinal presentation of secondary large B-cell lymphoma in patients with systemic lymphoma. *JAMA Ophthalmol* 2013;131(9):1151-1158.
- 11 Cassoux N, Merle-Beral H, Leblond V, Bodaghi B, Miléa D, Gerber S, Fardeau C, Reux I, Xuan KH, Chan CC, LeHoang P. Ocular and central nervous system lymphoma: clinical features and diagnosis. *Ocular Immunol Inflamm* 2000;8(4):243-250.
- 12 Abu Samra K, Oray M, Ebrahimiadib N, Lee S, Anesi S, Foster CS. Intraocular lymphoma: descriptive data of 26 patients including clinico-pathologic features, vitreous findings, and treatment outcomes. *Ocul Immunol Inflamm* 2018;26(3):347-352.
- 13 Li MD, Ye JJ. Research progress in primary intraocular lymphoma. Chin J Ophthalmol 2015;51(10):795-800.
- 14 Velez G, de Smet MD, Whitcup SM, Robinson M, Nussenblatt RB, Chan CC. Iris involvement in primary intraocular lymphoma: report of two cases and review of the literature. *Surv Ophthalmol* 2000;44(6):518-526.
- 15 Reid JP, Puglis CL, Slagle WS. Intraocular mantle cell lymphoma of the iris. Optom Vis Sci 2014;91(4 Suppl 1):S25-S29.
- 16 Venkatesh R, Bavaharan B, Mahendradas P, Yadav NK. Primary vitreoretinal lymphoma: prevalence, impact, and management challenges. *Clin Ophthalmol* 2019;13:353-364.
- 17 Sugita S, Takase H, Sugamoto Y, Arai A, Miura O, Mochizuki M. Diagnosis of intraocular lymphoma by polymerase chain reaction analysis and cytokine profiling of the vitreous fluid. *Jpn J Ophthalmol* 2009;53(3):209-214.
- 18 Frenkel S, Hendler K, Siegal T, Shalom E, Pe'er J. Intravitreal methotrexate for treating vitreoretinal lymphoma: 10 years of experience. *Br J Ophthalmol* 2008;92(3):383-388.

- 19 Chan CC, Rubenstein JL, Coupland SE, Davis JL, Harbour JW, Johnston PB, Cassoux N, Touitou V, Smith JR, Batchelor TT, Pulido JS. Primary vitreoretinal lymphoma: a report from an International Primary Central Nervous System Lymphoma Collaborative Group symposium. *Oncologist* 2011;16(11):1589-1599.
- 20 Riemens A, Bromberg J, Touitou V, Sobolewska B, Missotten T, Baarsma S, Hoyng C, Cordero-Coma M, Tomkins-Netzer O,

Rozalski A, Tugal-Tutkun I, Guex-Crosier Y, Los LI, Bollemeijer JG, Nolan A, Pawade J, Willermain F, Bodaghi B, ten Dam-van Loon N, Dick A, Zierhut M, Lightman S, Mackensen F, Moulin A, Erckens R, Wensing B, le Hoang P, Lokhorst H, Rothova A. Treatment strategies in primary vitreoretinal lymphoma: a 17-center European collaborative study. *JAMA Ophthalmol* 2015;133(2):191-197.

### CORRIGENDUM

### Real-world outcomes of two-year Conbercept therapy for diabetic macular edema

Yong Cheng, Li Yuan, Ming-Wei Zhao, Tong Qian

(Int J Ophthalmol 2021;14(3):416-422, DOI: 10.18240/ijo.2021.03.14)

The authors wish to revise the Figure 5 as follow: The authors apologize for any inconvenience caused by this error.

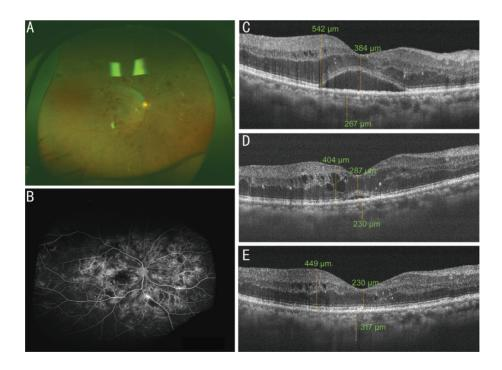

### Int J Ophthalmol, Vol. 14, No. 4, Apr.18, 2021 www.ijo.cn Tel: 8629-82245172 8629-82210956 Email: ijopress@163.com