Review Article

Intraorbital wooden foreign bodies: case series and literature review

Ya-Yan You, Bing-Jie Shi, Xin-Yan Wang, Jin Chen, Zheng-Rong Wang, Xing-Hua Wang, Fa-Gang Jiang

Department of Ophthalmology, Union Hospital, Tongji Medical College, Huazhong University of Science and Technology, Wuhan 430022, Hubei Province, China **Co-first authors:** Ya-Yan You and Bing-Jie Shi **Correspondence to:** Fa-Gang Jiang and Xing-Hua Wang.

Department of Ophthalmology, Union Hospital, Tongji Medical College, Huazhong University of Science and Technology, Wuhan 430022, Hubei Province, China. fgjiang@ hotmail.com; xinghua_wang@hust.edu.cn

Received: 2021-06-10 Accepted: 2021-08-11

Abstract

• Intraorbital wooden foreign bodies (IOWFBs) constitute a relatively rare ocular trauma, which occupy a special type of intraorbital foreign bodies (IOFBs). Data regarding IOWFBs must be obtained from case reports or small case series due to their rarity. Here, we reported 5 cases of IOWFBs and reviewed the related literatures, which could provide comprehensive information regarding the clinical manifestations, diagnosis, and surgical treatment of IOWFBs. Combined with the published literature, a total of 51 independent cases were counted after we added 5 cases. Among them, the number of male and female patients was 35 and 16 respectively; the mean age was 27.3±18.2 (range 1-66)y. Obviously, the disorder seemed to occur mainly in young and middle-aged people. Because of the diversity in the clinical manifestations and imaging characteristics of IOWFBs, misdiagnosis and missed diagnosis often occur during the initial visit. Delayed diagnosis may lead to a high risk of orbital infection caused by IOWFBs. Surgery is the treatment of choice for most patients; however, the missed diagnosis and residue of foreign bodies after previous surgery cannot be ignored. Therefore, an accurate diagnosis is governed by the detailed trauma history, careful ocular examination, close observation of clinical manifestations, correct imaging diagnosis [e.g., magnetic resonance imaging (MRI) or computerized tomography (CT)], and timely and completely elimination of IOWFBs.

• KEYWORDS: orbit; foreign body; wooden; trauma; infection

DOI:10.18240/ijo.2021.10.21

Citation: You YY, Shi BJ, Wang XY, Chen J, Wang ZR, Wang XH, Jiang FG. Intraorbital wooden foreign bodies: case series and literature review. *Int J Ophthalmol* 2021;14(10):1619-1627

INTRODUCTION

I ntraorbital foreign bodies (IOFBs) are typically caused by a high-velocity trauma to the orbit but may also occur after relatively trivial trauma^[1], constitute 16.7% of orbital injuries^[2-4]. While most IOFBs are metallic or glass particles, intraorbital wooden foreign bodies (IOWFBs) are relatively rare^[5]. However, compared with metals and glasses, IOWFBs could induce much higher risk if misdiagnosed or missed diagnosis, and severe intraorbital complications, such as orbital cellulitis, abscess formation, exophthalmos, and extraocular muscle damage might occur^[6].

The diagnosis of IOWFBs is sometimes difficult due to insufficient information regarding history of trauma, as well as the insufficiency in the external signs. In addition, radiologic diagnosis of IOWFBs is always uncertain and quite difficult, because the low density of IOWFBs is similar to air and adipose tissue on initial computed tomography (CT)^[4]. Therefore, IOWFBs are frequently omitted and may not be confirmed until days or months after the initial injury. For better understanding and management of IOWFBs, we report here a review that included literature from PubMed and Web of Science as well as our five cases (Tables 1^[6-48] and 2). The purpose is to provide comprehensive information regarding the clinical manifestations, diagnosis, and surgical treatment of IOWFBs.

METHODS OF SEARCH

Relevant literatures were reviewed through a search of the PubMed and Web of Science database (1971 to December 01, 2019). The search terms included "intraorbital foreign body"; "intraorbital plant foreign body" or "intraorbital organic foreign body" or "intraorbital wooden foreign body" and "case report" or "case series". After removal of the review articles and duplicate publications, 72 articles were included. The full texts were reviewed, 24 articles excluded with reasons: full text is not English, or full text is not available, or the study was performed in animals, or non-wooden intraorbital foreign body. Finally, we included 43 case reports with 46 patients (Table 1), and five case series with 108 patients who had IOWFBs (Table 3). Informed consent was obtained from the patient for publication of this case report details.

ORIGINAL CASE REPORTS

Case 1 A 30-year-old man presented to the local hospital with pain and complete ptosis in his left eye after a fall in a farmland. There was no light perception in his left eye and the wound was visible in the lower eyelid (Figure 1A). No foreign body was found on CT, and then the emergency debridement was performed. Since a purulent fistula was exhibited after surgery, he was admitted to our hospital three days later. A low-density foreign body was found in the reexamination CT (Figure 1B), which was also confirmed in magnetic resonance imaging (MRI; Figure 1C). Aspergillus infection was confirmed based on a fungal test. Eventually, a branch approximately 5 cm long were removed, and the sinus was repaired surgically under general anesthesia (Figure 1D). The patient's wound was healed one week postoperatively, but the complete blindness, ptosis and eyeball fixation continued without any improvement.

Case 2 A 33-year-old man had complaints of right eyelid swelling and binocular diplopia for 2wk after an accident fall in an orchard. The wound in the lower eyelid of his right eye had been sutured in the local hospital (Figure 2A). The patient's best-corrected visual acuity was 20/25 OD and 20/20 OS. The right eye had a fistula with mucinous secretions in the lower eyelid, with conjunctival congestion, subconjunctival hemorrhage, exophthalmos, and ocular movement restriction. Surgical exploration was still performed due to the clinical manifestations, although no foreign body was found in CT and MRI (Figure 2B, 2C). Ultimately, 19 branches and debris were successfully removed (Figure 2D).

Case 3 A 46-year-old man suffered an injury caused by a wooden chopstick in a fight 2d prior. He was transferred to our hospital with a round wound above the inner canthus of the right eyelid (Figure 3A), accompanied by pain in eye movement, facial numbness, difficulty in mouth opening and weakness in mastication. Ophthalmologic examination revealed conjunctival congestion and chemosis, extraocular movement restriction with mild proptosis, and 25/20 visual acuity. CT showed a low-density tubular foreign body extended from the right orbit to the masseter muscle (Figure 3B). MRI also showed the trajectory of this low-signal foreign body (Figure 3C). With general anesthesia, a cross-orbital wooden chopstick was successfully extracted (Figure 3D).

Case 4 A 9-year-old boy was transferred from a local hospital for "potential IOFBs" following a penetrating injury to the

right eyelid by a bamboo stick. Ophthalmic evaluation revealed a swollen right upper eyelid with a 2-cm sutured wound, and severe ptosis that covered two-thirds of the cornea (Figure 4A). CT suggested two wooden foreign bodies in the orbit (Figure 4B), but MRI was negative (Figure 4C). Unexpectedly, during surgical exploration, four wooden debris (three large and one small) were removed from the orbit (Figure 4D). No complications were observed after half a year follow-up.

Case 5 A 3-year-old girl presented to our hospital with a 2×1 cm² mass on the left upper eyelid (Figure 5A). Her parents reported that she had been stabbed by a sesame stick on her left upper eyelid, 2y prior. According to the orbital CT and B-ultrasound examination (Figure 5B, 5C), and combined with trauma history and presentation, wooden foreign bodies were suspected in the orbit. During surgery, two pieces of sesame stem residue and the eyelid abscess were removed (Figure 5D). The patient exhibited no complications in the follow-up after three months.

The following information of 51 patients was extracted from our case and the published case reports: sex, age, the eye, cause, duration, clinical features, entry site, extraorbital tissue injury, number of surgeries and imaging findings.

DISCUSSION AND LITERATURE REVIEW Demographic Date

Frequency/incidence Although IOFBs occur with a frequency of 16.7% orbital injuries, the incidence of IOWFBs in general population are not available.

Sex and age IOWFBs have been reported to mainly occur in young and middle-aged men^[19,49-50]. Of the 51 patients with IOWFBs, 35 (68.6%) were male and 16 (31.4%) were female (Table 2); the mean age was $27.3\pm18.2y$ (range 1-66y).

Cause of Injuries and Original Traumatic Entrance Of the 51 patients in this review, the main causes of injuries in IOWFBs were falls and stabs, accounting for 49% (n=25/51) and 41.2% (n=21/51), respectively (Table 2). The most original traumatic entrances of the 51 patients were eyelid (n=36/51, 70.6%) and conjunctiva (n=7/51, 13.7%; Table 2), which were consistent with Shelsta *et al*^[51] (9/23, 39.1% in eyelid and 10/23, 43.5% in conjunctiva) and Li *et al*^[51] (11/14, 78.6% in eyelid and 3/14, 21.4% in conjunctiva; Table 3).

Clinical Features

Presenting symptoms Periorbital redness and swelling, conjunctival congestion and chemosis, ptosis, proptosis, extraocular movement restriction, and visual impairment have been reported as common clinical manifestations of IOWFBs^[41]. Consistent with these manifestations, the 51 cases revealed that the most common manifestation of IOWFBs was extraocular movement restriction (n=27/51, 52.9%), followed by visual impairment (n=25/51, 49.0%; Table 2); blindness may occur in patients with severe injuries, as reported in

Table 1 Summary of the 51 cases of intraorbital wooden foreign bodies	51 case	s of intraorbital	l wooden foreign bodies			
Author/year	Sex/age (y)	Cause/duration	Manifestation/vision impairment/entry site	No Extraorbital tissue injury sury	No. of surgeries	Imaging/FB identified on initial imaging
Green, $1990^{[7]}$	M/14	Stab/NA	Ptosis, proptosis, EOM restriction/NLP/upper eyelid	No	2	X-ray ^b , CT ^b , MRI ^a /missed
	M/25	Stab/2d	Purulent discharge, proptosis, EOM restriction/decrease/upper eyelid	No	-	CT ^b , USG ^a , MRI ^a /missed
Mutlukan, 1991 ^[8]	M/41	Fall/NA	Ptosis, proptosis, EOM restriction, intracerebral abscess/NLP/lower eyelid	Right frontal lobe	1	X-ray ^b , CT ^b , CT ^b /missed
Cartwright, 1995 ^[9]	F/9	Fall/<1d	Proptosis, abscess/no/15mm below lower eyelid	No	2	CT ^b , USG ^a /missed
Ho, 1996 ^[10]	L/M	Fall/3d	EOM restriction/NA/inferior fomix	Maxillary sinus	2	CT ^a , MRI ^a /identified
Akgüner, 1998 ^[11]	M/43	Self-inflicted/6mo	Ptosis, purulent discharge, EOM restriction/decrease/medial canthus	Ethmoidal sinus	1	MRI ^a /identified
Kahler, 1998 ^[12]	M/1.25	Fall/2d	Ptosis, proptosis, cellulitis/NA/lower eyelid	Prepontine cistern, caudal pons	1	CT ^b , MRI ^a , MRA ^a /missed
Matsumoto, 1998 ^[13]	M/57	Stab/NA	Eyelid linear wound/NLP/medial aspect of eyelid	Suprasellar cistern	1	CT ^a , MRI ^a /identified
Weinacht, 1998 ^[14]	F/12	Stab/last for 2y	EOM restriction, RAPD/decrease/conjunctiva	No	1	X-ray ^b , CT ^b , MRI ^a /missed
Tsaloumas, 1998 ^[15]	F/1.7	Fall/2d	Purulent discharge, EOM restriction/NA/lateral fornix	No	1	X-ray ^b /missed
	6/W	Fall/8d	Purulent discharge, proptosis, diplopia, EOM restriction, orbital abscess/no/upper eyelid	No	1	CT ^a /identified
van der Wal, 2000 ^[16]	M/14	Stab/10mo	Mass/no/lateral upper eyelid	No	1	CT ^a /identified
Liu, $2002^{[17]}$	M/19	Stab/last for 10mo	Fistula, proptosis, lid abscess/decrease/lower eyelid	Frontal basal area	4	CT ^a , CT ^a , MRI ^a , USG ^b /identified
	M/20	Stab/last for 6mo	Fistula, proptosis, ptosis, exotropia, EOM restriction/decrease/NA	Left subfrontal region	3	CT^{b} , CT^{b} , $MRI^{b}/missed$
Maruya, 2002 ^[18]	F/56	Stab/13d	Eyelid swollen/no/lower eyelid	Brain	2	CT ^b , CT ^b , MRI ^b , CT ^a , MRI ^a /missed
Tite, 2002 ^[19]	F/24	Stab/5d	Diplopia/no/inferior conjunctival fornix	No	1	CT ^b , CT ^a /missed
Banerjee, $2003^{[20]}$	M/23	Stab/6mo	Purulent discharge, sinus, mass/no/upper eyelid	No	0	X-ray ^b /missed
Yoshii, 2004 ^[21]	F/70	NA/2mo	EOM restriction, abscess/decrease/conjunctiva	No	2	X-ray ^b , USG ^b , CT ^b , MRI ^a /missed
Adesanya, $2007^{[22]}$	M/41	Fall/1d	Diplopia, periorbital cellulitis, EOM restriction/no/lower eyelid	No	1	CT ^a /identified
Kantarci, $2007^{[23]}$	M/28	Stab/NA	Periorbital edema and tenderness/NA/medial aspect of the base of orbit	Neck, nasopharynx	1	CT ^a , MDCT ^a /identified
Yamashita, $2007^{[24]}$	F/4	Fall/<1d	EOM restriction/decrease/medial margin of lower eyelid	No	1	CT ^a /identified
Edgington, 2008 ^[25]	M/26	Stab/NA	Proptosis, anisocoria, EOM restriction/decrease/lower eyelid	Maxillary sinus	4	CT ^b /missed
Graham, 2008 ^[26]	F/34	Fall/7d	EOM restriction/NA/upper eyelid	Ethmoid and maxillary sinuses	1	CT ^b /missed
John, 2008 ^[27]	M/19	Fall/18mo	Non-axial proptosis, sinus, limitation of elevation, mass/no/infraorbital margin	No	2	CT ^b /missed
Lakshmanan, 2008 ^[28]	M/10	Fall/3d	Proptosis, diplopia, abscess, periorbital cellulitis, EOM restriction/decrease/upper eyelid	No	-	CT ^b /missed
Close, 2009 ^[29]	M/1	Fall/3d	Periorbital cellulitis/no/NA	No	2	CT ^a , USG ^a /identified
Dunn, 2009 ^[30]	F/53	Kicked/NA	Ptosis, proptosis/decrease/superior eyelid margin	Cavernous sinus	1	CT ^a , MRI ^a /identified
Shein-Filipowicz, 2010 ^[31]	M/32	Fall/NA	Proptosis, abscess, EOM restriction/decrease/borderline of lower eyelid and cheek	No	-	X-ray ^b , B-scan ^a , A-scan ^a , CT ^a , MRI ^a /missed
Nagae, 2011 ^[32]	6/W	Fall/NA	Proptosis/no/NA	No	1	CT ^a , MRI ^a /identified
Shinder, 2011 ^[33]	F/51	Fall/NA	Proptosis, blepharoptosis/decrease/inferior to the brow	No	2	CT ^b /missed

 Int J Ophthalmol,
 Vol. 14,
 No. 10,
 Oct.18,
 2021
 www.ijo.cn

 Tel:
 8629-82245172
 8629-82210956
 Email:
 ijopress@163.com

	(y)	Cause/duration	Manifestation/vision impairment/entry site	Extraorbital tissue injury	surgeries	Imaging/FB identified on initial imaging
	M/39	Stab/5d	Periorbital cellulitis, abscess/no/central lower eyelid	No	-	CT ^b /missed
Łysoń, 2013 ^[35] N	M/30	Stab/5d	Diplopia, EOM restriction/no/medial aspect of orbit	No	7	CT ^a , MRI ^a /identified
Borkar, 2014 ^[36]]	F/10	Fall/NA	EOM restriction/NLP/medial portion of eye	Cavernous sinus	1	CT ^a /identified
Panda, 2014 ^[37] N	M/22	Stab/NA	Proptosis, sinus, EOM restriction, RAPD/NLP/medial canthus	Ethmoidal sinus	5	CT ^a , MRI ^a /identified
Hamilton, 2014 ^[38]	F/36	Stab/6h	FB protruding, proptosis, EOM restriction, RAPD/no/eyebrow	No	1	CT ^a /identified
Sitaula, 2015 ^[39]	F/24	Fall/2d	FB protruding, ptosis, EOM restriction/decrease/below eyebrow	No	1	CT ^a /identified
Jusué-Torres, 2016 ^[40]	F/66	Fall/NA	Orbital infection/decrease/upper eyelid	Ethmoid sinus, right sphenoid sinus	1	CT ^b , CT ^a , MRI ^a , missed
Di Gaeta, $2017^{[41]}$ N	M/40	Stab/NA	Diplopia, EOM restriction, abscess/no/conjunctiva	No	1	X-ray ^b , USG ^b , CT ^a , MRI ^a /missed
Bayramoğlu, 2018 ^[42] N	M/35	Stab/10d	Ptosis/no/nasal side of eyebrow	No	2	CT ^a /identified
Kim, 2018 ^[6]	M/56	Fall/2mo	Pus discharge, diplopia, orbital cellulitis, EOM restriction/no/superomedial upper eyelid	No	7	CT ^b , CT ⁴ /missed
Natung, 2018 ^[43]	M/5	Fall/7d	Discharge/LP/lateral aspect of inferior eyelid	Nasal cavity	2	USG ^b , CT ^b , CT ^a /missed
Singh, 2018 ^[44]	M/48	Stab/18mo	Purulent sinus, ptosis/no/upper eyelid	No	1	CT ^b , MRI ^a /missed
Fernández-Montalvo, 2019 ^[45] N	M/28	Car accident/2y	Diplopia, EOM restriction/no/inferior bulbar conjunctiva	No	2	CT ^b , MRI ^b , CT ^b , MRI ^b /missed
Chehade, 2019 ^[46]	F/25	NA/NA	Abscess/NLP/Iower lid	Cavernous sinus	2	CT ^a , MRI ^a /identified
Scofield-Kaplan, 2019 ^[47]	M/3	Fall/3d	Orbital cellulitis/no/lower lid	No	1	CT ^a /identified
Del Verme, 2020 ^[48] N	M/48	Fall/NA	Conjunctival chemosis, ophthalmoplegia/amaurosis/medial canthus	Sphenoidal sinus, cavernous sinus	1	CT ^a , MRI ^a /identified
Case 1 N	M/30	Fall/3d	Purulent sinus, ptosis, EOM restriction/NLP/ lower eyelid	No	2	CT ^b , CT ^a , MRI ^a /missed
Case 2	M/33	Fall/2wk	Sinus, diplopia, conjunctival congestion, subconjunctival hemorrhage, exophthalmos/ decrease/ lower eyelid	No	7	CT ^b , CT ^b , MRl ^b /missed
Case 3 N	M/46	Fall/2d	Conjunctival congestion and chemosis, EOM restriction, proptosis/decrease/ upper eyelid	Masseter muscle	1	CT ^a , MRI ^a / identified
Case 4	6/W	Stab/6d	Ptosis, ophthalmodynia/no/upper eyelid	No	2	CT ^a , MRI ^b / identified
Case 5	F/3	Stab/2y	Eyelid mass/no/upper eyelid	No	1	CT ^a , USG ^a / identified

Ultrasonography; WFB: Wooden foreign body.^aThe discovery of a foreign body; ^bNo foreign body has been found.

Intraorbital wooden foreign bodies

Table 2 Characteristics of 51	cases of intraorbital wooden foreign
bodies	

Characteristics	n (%)
Sex (<i>n</i> =51)	~ /
Male	35/51 (68.6)
Female	16/51 (31.4)
Cause of injuries $(n=51)$	
Falls	25/51 (49.0)
Stabs	21/51 (41.2)
Others	5/51 (9.8)
Entry sites (<i>n</i> =51)	
Eyelid	36/51 (70.6)
Conjunctiva	7/51 (13.7)
Others	8/51 (15.7)
Presenting symptoms	
EOM restriction	27/51 (52.9)
Visual impairment	25/51 (49.0)
Proptosis	18/51 (35.3)
Ptosis	11/51 (21.6)
Diplopia	9/51 (17.6)
Mass	4/51 (7.8)
Signs of infection	
Number of infected patients	27/51 (52.9)
Purulent abscess	9/51 (17.6)
Discharge	7/51 (13.7)
Fistula/sinus	8/51 (15.7)
Cellulitis	8/51 (15.7)
Extraorbital tissue injury	
Number of injured	19/51 (37.3)
Craniocerebral structure	10/51 (19.6)
Paranasal sinus	6/51 (11.8)
Other tissues	3/51 (5.9)
Received imaging examination (<i>n</i> =51)	
CT scan	48/51 (94.1)
Diagnosis in initial CT	25/48 (52.1)
missed diagnosis in initial CT	23/48 (47.9)
MRI scans	26/51 (51.0)
Diagnosis in initial MRI	21/26 (80.8)
Missed diagnosis in initial MRI	5/26 (19.2)
Missed diagnosis by all initial images	27/51 (52.9)
Received surgical treatment ($n=50$)	
Diagnosis in initial surgery	36/50 (72.0)
Completely removed FB	29/36 (80.6)
FB residue	7/36 (19.4)
Missed diagnosis in initial surgery	14/50 (28.0)
At least twice surgeries	21/50 (42.0)

EOM: Extraocular movement; FB: Foreign body. All initial images included X-ray, ultrasound, CT or MRI.

previous literatures^[7-8,13,36-37,46,48] and in our report (Case 1; Table 1). Less common clinical manifestations included diplopia (n=9/51, 17.6%) and mass (n=4/51, 7.8%); Table 2). These results revealed that the clinical manifestations of IOWFBs were diversified and non-specific.

Signs of infection The organic nature and porosity of wood make it easy for microorganism to adhere and grow^[12,23], retained wooden foreign bodies may cause suppuration^[6]. Among the 51 cases, 27 of 51 patients (52.9%) were infected, the signs of infection included purulent abscess (n=9/51, 17.6%), discharge (n=7/51, 13.7%), fistula/sinus (n=8/51, 15.7%) and cellulitis (n=8/51, 15.7%; Table 2). Consequently, it is essential to intervene in time when IOWFBs were suspected, as more than half of the IOWFBs may develop orbital infection.

Extraorbital Tissue Injury IOWFBs may extend to extraorbital tissue and cause serious complications, as shown in Case 3. Our review showed that 37.3% of the 51 patients had extraorbital tissue injuries; the most common extraorbital location invaded by IOWFBs was the craniocerebral structure (n=10/51, 19.6%), followed by paranasal sinus (n=6/51, 11.8%; Table 2). Therefore, the eyeball and the periocular tissue should be thoroughly examined when foreign bodies invade the orbit. If the extraorbital tissue is affected, consultations of neurologists or otolaryngologists are needed.

Imaging Diagnosis Since IOWFBs present non-specific clinical manifestations, missed diagnosis in the early stage of trauma is not rare. Reports by $\text{Liu}^{[52]}$, Shelsta *et al*^[5], and Li *et al*^[51] revealed preoperative missed diagnosis rates were 88.9%, 13.0%, and 21.4%, respectively (Table 3). Therefore, imaging modalities such as CT and MRI are needed in the discovery of IOWFBs; other imaging modalities, such as X-ray and ultrasound, are occasionally used^[53-54].

X-ray and ultrasound X-ray is not often used to detect IOWFBs because wood cannot be identified by this modality. Notably, the 4 of 51 patients^[20-21,31,41] initially underwent X-ray, but no foreign bodies were found. Ultrasound has an advantage in the diagnosis of long-lasting IOWFBs^[55], as shown in Case 5 (Table 1). The imaging findings include irregular space-occupying lesions of granulation tissue, low echo purulent cavity^[55] or strong echo spots within the lesion. However, ultrasound is rarely used in the clinical diagnosis of IOWFBs because foreign bodies are not always visible and cannot be accurately located in examinations^[31].

Computerized tomography CT is regarded as the gold standard^[44-45,47,53], even though the review showed that initial CT scan missed up to 47.9% (n=23/48) of IOWFBs (Table 2), which slightly differed from the 35% reported by Shelsta *et al*^[5] (Table 3). Studies have shown that manifestation of wood on CT varies with the interval since the trauma. In the acute stage, wood appears as a low-density similar to air, which is also common in orbital trauma. Thus, it is difficult to identify in the

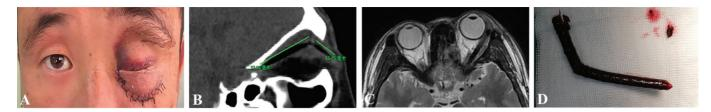

Figure 1 A 30-year-old man with an IOWFB in his left eye after falling in a field A: His left eye exhibited redness and swelling with a fistula that exuded discharge at the lower eyelid wound and the eye also demonstrated ptosis; B: The sagittal CT scan showed a thin tubular extremely low-density shadow (similar to gas shadow) in the orbit; C: A hypointense shadow appeared on T2-weighted images; D: A branch approximately 5 cm long was taken out.

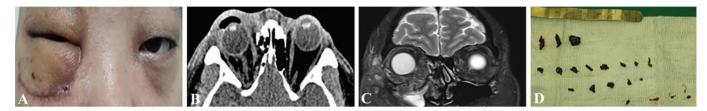

Figure 2 A 33-year-old man with IOWFBs in his right eye after falling A: Initial physical examination showed the palpebral fissure had become small and a skin suture was observed in the right lower eyelid with a fistula that exuded discharge; B: CT images revealed fracture of the right orbit and maxillary sinus, gas shadow accumulation around the right orbit, tortuosity of the right optic nerve, and swelling of extraocular muscles; C: MRI detected swelling of the right eyelid with effusion of the right maxillary sinus, as well as increased and mixed signal on T2-weighted images; D: 19 branches and debris of different sizes were taken out successfully.

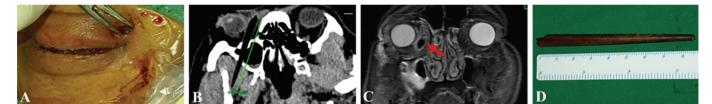

Figure 3 A 46-year-old man injured by a wooden chopstick from fighting A: A 46-year-old man with a round wound above the inner canthus of the right eyelid; B: CT images showed a tubular shadow in the right orbit, which was inclined downward from the inner canthus along the inner rear of the eyeball and extended to the masseter muscle; the images also showed fracture of the inferior orbital wall and outer wall of the right maxillary sinus; C: MRI examination showed a rod-shaped low signal shadow from the right orbit to the masseter muscle; D: An 8.6-cm wooden chopstick was removed through debridement.

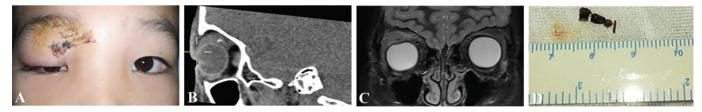

Figure 4 The photograph of a 9-year-old boy who was stabbed by a bamboo stick A: A swollen right upper eyelid with a 2-cm healed wound and upper eyelid ptosis that covered two-thirds of the cornea; B: CT scan manifested two slightly high-density nodular shadows located posterosuperior to the eyeball, which were 2×4 mm² and 1×2 mm² respectively; C: MRI revealed that the soft tissue in the upper part of the eyeball and the subcutaneous tissue of the upper eyelid were both thickened, and T2-weighted images showed that this thickening was uneven; D: Four wooden debris (three large and one small) were removed.

initial visit, especially for small pieces of wood. However, in the subacute stage, wood becomes moderate density similar to orbital fat^[2,6,49]. In the chronic stage, wood shows high density which is markedly visible on CT^[6].

Magnetic resonance imaging The wood appears hypointense

relative to intraorbital fat on all MRI scans, regardless of its hydration^[40]. Although we found that 19.2% (n=5/26) of IOWFBs in this review were still omitted in the initial MRI examination (Table 2). However, MRI scans are superior to CT in diagnosis of small pieces of wood, especially T1-

 Int J Ophthalmol,
 Vol. 14,
 No. 10,
 Oct.18,
 2021
 www.ijo.cn

 Tel:
 8629-82245172
 8629-82210956
 Email:
 ijopress@163.com

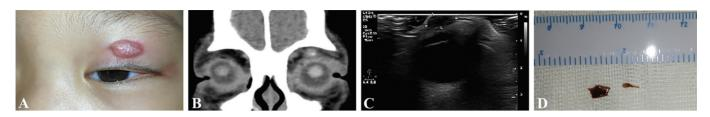

Figure 5 A 3-year-old girl presented with an eyelid mass for 2y A: A 3-year-old girl developed eyelid mass 2y after being stabbed by a sesame rod with the 2×1 cm² lump on the left upper eyelid; B: Coronal CT scan showed the swollen eyelid soft tissue with a small dot-like dense shadow; C: B-ultrasound images were suggestive of an 11.1×5.7 mm² low echo mass with irregular shape and clear boundary; D: Two pieces of sesame stem residue were removed.

Literature	Year	No.	Age/range (y)	Sex(n)	Duration	CT	MRI	Preoperative misdiagnosis	FB entry wound (<i>n</i>)	Complication (n)	Decreased vision
Liu ^[52]	2010	9	29/ 12-65	Male (7), female (2)	10d-42wk	6	3	8	NA	Draining fistula (4), abscess (1)	4
Shelsta et al ^[5]	2010	23	22/ 2-52	Male (22), female (1)	1d-17mo	22	NA	3	Palpebral skin (9), conjunctiva (10), NA (4)	NA	NA
Tas <i>et al</i> ^[53]	2014	32	21/ 4-52	Male (24), female (8)	3h-22mo	32	2	0	NA	Ptosis (3)	NA
Li et al ^[51]	2016	14	36/2-65	Male (11), female (3)	3h- 8mo	14	3	3	Skin (11), conjunctiva (3)	Abscess (8)	8

Table 3 Summary of case series of intraorbital wooden foreign bodies

CT: Computerized tomography; Duration: The time period from the orbital trauma to getting admitted to medical institutions; FB: Foreign body; MRI: Magnetic resonance imaging; NA: Not available. The number of patients represented by Arabic numerals in parentheses.

weighted images^[48,56]. Both T1-weighted and proton density sequences show brighter images of fatty tissue, compared with T2-weighted sequences. Thus, the contrast between fatty tissue and wood is more obvious because the adipose tissue is brighter^[56]. Furthermore, T1-weighted images require less scanning time than proton density or T2-weighted images, which could reduce the probability of motion artifacts during imaging^[56]. Therefore, T1-weighted images are better than proton density or T2-weighted images for diagnosis of IOWFBs. Overall, MRI should be performed if a wooden foreign body is suspected despite a negative CT^[38].

Missed diagnosis by all initial images The overall rate of missed diagnosis of IOWFBs by all initial imaging examinations (including X-ray, ultrasonography, CT, or MRI) was 52.9% (n=27/51; Table 2). It emphasizes that IOWFBs cannot be completely excluded despite the negative imaging. Long-term follow-up and the re-examination of imaging should be suggested.

Treatment Strategy Surgery remains the preferred treatment for IOWFBs. In this review, surgeries were performed in 50 of 51 patients with IOWFBs. Of these, the rate of missed diagnosis and the rate of residual foreign bodies before the initial surgeries were 28.0% (n=14/50) and 19.4% (n=7/36), respectively (Table 2). Just as foreign bodies were not noticed during the debridement in local hospital in our Case 1 and 2. About 42.0% (n=21/50) of patients received at least twice surgeries (Table 2). Therefore, in terms of surgery, we suggest: First, the original traumatic entrance, the top of a fistula, the center of a granuloma and abscess can be chosen for the initial surgical incision; Second, since the wood usually shatters, meticulous exploration needs to continue despite the discovery of a foreign body; Last, if a fistula or an abscess exists, complete removal of the necrotic tissue, irrigation of antibiotic saline and placement of a drainage strip is essential.

Management However, there were several suggestions for the treatment of IOWFBs patients. First of all, we should evaluate the severity of trauma patient at the first visit. For the patients with orbital or ocular open wound, we should consider emergency surgery of debridement and suture. However, CT examination should be suggested for the patient with suspicious orbital foreign bodies. Furthermore, MRI examination should be recommended for the patients who was suspected of IOWFBs and ruled out of metal foreign body by CT examination. Second, attention should be paid to the details of foreign body removal surgery. Careful exploration and thorough removal of necrotic tissue during the surgery could help avoid residual foreign bodies. Meanwhile, intraoperative irrigation with antibiotic saline and postoperative anti-infection treatment could reduce postoperative infection and improve the prognosis of patients. Last but not least, we should notice the postoperative infection and suspicious residual of broken or decomposed foreign bodies after surgery. The re-examination of CT and MRI imaging should be suggested if the sign of infection presents, such as fistula or abscess. Also, long-term follow-up is necessary for the local chronic inflammatory and formation of foreign body granuloma.

CONCLUSION

IOWFBs are uncommon in patients with orbital trauma, and

Intraorbital wooden foreign bodies

are mainly encountered in young men. Due to the diversity in the clinical manifestations and imaging characteristics of IOWFBs, misdiagnosis and missed diagnosis often occur during the initial visit. An accurate diagnosis requires a detailed trauma history, careful ocular examination, as well as empirical reading of imaging examinations. Although CT is regarded as the gold standard, MRI scans are superior to CT in diagnosis of small pieces of wood. Surgery is the preferred treatment, in which the surgeons should carefully remove all foreign bodies and residual fragments will result orbital infection. Postoperative sinus drainage and systemic antibiotic treatments are necessary.

ACKNOWLEDGEMENTS

Foundations: Supported by the National Natural Science Foundation of China (No.81900912); Project of Natural Science Foundation of Hubei Province (No.2019CFB700).

Conflicts of Interest: You YY, None; Shi BJ, None; Wang XY, None; Chen J, None; Wang ZR, None; Wang XH, None; Jiang FG, None.

REFERENCES

- 1 Gordon AA, Tran LT, Phelps PO. Eyelid and orbital trauma for the primary care physician. *Disease-a-Month* 2020;66(10):101045.
- 2 Szabo B, Pascalau R, Bartoè D, Bartos A, Szabo I. Intraorbital penetrating and retained foreign bodies - a neurosurgical case series. *Turk Neurosurg* 2019;29(4):538-548.
- 3 Khanam S, Agarwal A, Goel R, Rathie N, Raut A, Raghav S, Kumar S, Chhabra M, Singh S, Kumar S. Clinical presentation and management strategies in intraorbital foreign bodies. *Case Rep Ophthalmol Med* 2021;2021:6645952.
- 4 Grewal AM, Singh M, Yadav D, Kaur M, Singh J, Sharma M, Zadeng Z, Gupta P. Long-term ophthalmic anatomical and functional outcomes after surgical removal of intraorbital foreign bodies. *Eur J Ophthalmol* 2021;31(1):263-270.
- 5 Shelsta HN, Bilyk JR, Rubin PA, Penne RB, Carrasco JR. Wooden intraorbital foreign body injuries: clinical characteristics and outcomes of 23 patients. *Ophthalmic Plast Reconstr Surg* 2010;26(4):238-244.
- 6 Kim YH, Kim H, Yoon ES. Unrecognized intraorbital wooden foreign body. Arch Craniofac Surg 2018;19(4):300-303.
- 7 Green BF, Kraft SP, Carter KD, Buncic JR, Nerad JA, Armstrong
 D. Intraorbital wood. Detection by magnetic resonance imaging. *Ophthalmology* 1990;97(5):608-611.
- 8 Mutlukan E, Fleck BW, Cullen JF, Whittle IR. Case of penetrating orbitocranial injury caused by wood. *Br J Ophthalmol* 1991;75(6):374-376.
- 9 Cartwright MJ, Kurumety UR, Frueh BR. Intraorbital wood foreign body. Ophthalmic Plast Reconstr Surg 1995;11(1):44-48.
- 10 Ho VT, McGuckin JF Jr, Smergel EM. Intraorbital wooden foreign body: CT and MR appearance. AJNR Am J Neuroradiol 1996;17(1):134-136.
- 11 Akgüner M, Atabey A, Top H. A case of self-inflicted intraorbital injury: wooden foreign body introduced into the ethmoidal sinus. *Ann*

Plast Surg 1998;41(4):422-424.

- 12 Kahler RJ, Tomlinson FH, Eisen DP, Masel JP. Orbitocranial penetration by a fern: case report. *Neurosurgery* 1998;42(6):1370-1373.
- 13 Matsumoto S, Hasuo K, Mizushima A, Mihara F, Fukui M, Shirouzu T, Masuda K. Intracranial penetrating injuries via the optic canal. *AJNR Am J Neuroradiol* 1998;19(6):1163-1165.
- 14 Weinacht S, Zaunbauer W, Gottlob I. Optic atrophy induced by an intraorbital wooden foreign body: the role of CT and MRI. J Pediatr Ophthalmol Strabismus 1998;35(3):179-181.
- 15 Tsaloumas MD, Potamitis T, Kritzinger EE. Two cases of retention of wooden foreign bodies in orbit of eye. *BMJ* 1998;316(7141):1363-1364.
- 16 van der Wal KG, Boukes RJ. Intraorbital bamboo foreign body in a chronic stage: case report. Int J Oral Maxillofac Surg 2000;29(6):428-429.
- 17 Liu D, Al Shail E. Retained orbital wooden foreign body: a surgical technique and rationale. *Ophthalmology* 2002;109(2):393-399.
- 18 Maruya J, Yamamoto K, Wakai M, Kaneko U. Brain abscess following transorbital penetrating injury due to bamboo fragments—case report. *Neurol Med Chir (Tokyo)* 2002;42(3):143-146.
- 19 Tite DJ, Batstone MD, Lynham AJ, Monsour FN, Chapman PJ. Penetrating orbital injury with wooden foreign body initially diagnosed as an orbital floor blowout fracture. ANZ J Surg 2002;72(7):529-530.
- 20 Banerjee A, Das A, Agarwal PK, Banerjee AR. Late spontaneous extrusion of a wooden intraorbital foreign body. *Indian J Ophthalmol* 2003;51(1):83-84.
- 21 Yoshii M, Enoki T, Mizukawa A, Okisaka S. Intraorbital wooden foreign body. *Acta Ophthalmol Scand* 2004;82(4):492-493.
- 22 Adesanya OO, Dawkins DM. Intraorbital wooden foreign body (IOFB): mimicking air on CT. *Emerg Radiol* 2007;14(1):45-49.
- 23 Kantarci M, Ogul H, Karasen RM. Detection of a giant wooden foreign body with multidetector computed tomography and multiplanar reconstruction imaging. *Am J Emerg Med* 2007;25(2):211-213.
- 24 Yamashita K, Noguchi T, Mihara F, Yoshiura T, Togao O, Yoshikawa H, Honda H. An intraorbital wooden foreign body: description of a case and a variety of CT appearances. *Emerg Radiol* 2007;14(1):41-43.
- 25 Edgington BD, Geist CE, Kuo J. Intraorbital organic foreign body in a tree surgeon. *Ophthalmic Plast Reconstr Surg* 2008;24(3):237-238.
- 26 Graham RM, Smyth KL, Langton SG. Intraorbital wooden foreign body. J Oral Maxillofac Surg 2008;66(11):2377-2379.
- 27 John SS, Rehman TA, John D, Raju RS. Missed diagnosis of a wooden intra-orbital foreign body. *Indian J Ophthalmol* 2008;56(4):322-324.
- 28 Lakshmanan A, Bala S, Belfer KF. Intraorbital organic foreign body a diagnostic challenge. *Orbit* 2008;27(2):131-133.
- 29 Close JK, Shiels WE 2nd, Foster JA, Powell DA. Percutaneous ultrasound-guided intraorbital foreign body removal. *Ophthalmic Plast Reconstr Surg* 2009;25(4):335-337.
- 30 Dunn IF, Kim DH, Rubin PA, Blinder R, Gates J, Golby AJ. Orbitocranial wooden foreign body: a pre-, intra-, and postoperative chronicle: case report. *Neurosurgery* 2009;65(2):E383-E384; discussion E384.
- 31 Shein-Filipowicz A, Kaźmierczak R, Kostkiewicz B, Sempińska-Szewczyk J, Sankowski A. Itraorbital organic foreign body -

Int J Ophthalmol, Vol. 14, No. 10, Oct.18, 2021 www.ijo.cn Tel: 8629-82245172 8629-82210956 Email: ijopress@163.com

radiological methods in diagnosis - case report. *Pol J Radiol* 2010;75(3):55-60.

- 32 Nagae LM, Katowitz WR, Bilaniuk LT, Anninger WV, Pollock AN. Radiological detection of intraorbital wooden foreign bodies. *Pediatr Emerg Care* 2011;27(9):895-896.
- 33 Shinder R, Gutman J, Gunasekera CD, Connor M, Nakra T. Occult orbital organic foreign body. *Ophthalmic Plast Reconstr Surg* 2011;27(6):463-464.
- 34 Mahmood U, Hiro M, Pappas-Politis E, Payne WG. Intraorbital wooden foreign body. *Eplasty* 2012;12:ic1.
- 35 Łysoń T, Sieskiewicz A, Rogowski M, Mariak Z. Transnasal endoscopic removal of intraorbital wooden foreign body. *J Neurol Surg A Cent Eur Neurosurg* 2013;74(Suppl 1):e100-e103.
- 36 Borkar SA, Garg K, Garg M, Sharma BS. Transorbital penetrating cerebral injury caused by a wooden stick: surgical nuances for removal of a foreign body lodged in cavernous sinus. *Childs Nerv Syst* 2014;30(8):1441-1444.
- 37 Panda BB, Kim UR. Complications of retained intraorbital wooden foreign body. *Oman J Ophthalmol* 2014;7(1):38-39.
- 38 Hamilton A, Meena M, Lawlor M, Kourt G. An unusual case of intraorbital foreign body and its management. *Int Ophthalmol* 2014;34(2):337-339.
- 39 Sitaula S, Gautam V. Intraorbital wooden foreign body: a case report. J Kathmandu Med Coll 2015;3(3):119-121.
- 40 Jusué-Torres I, Burks SS, Levine CG, Bhatia RG, Casiano R, Bullock R. Wooden foreign body in the skull base: how did we miss it? *World Neurosurg* 2016;92:580.e5-580580.e9.
- 41 Di Gaeta A, Giurazza F, Capobianco E, Diano A, Muto M. Intraorbital wooden foreign body detected by computed tomography and magnetic resonance imaging. *Neuroradiol J* 2017;30(1):88-91.
- 42 Bayramoğlu SE, Sayın N, Erdogan M, Yıldız Ekinci D, Uzunlulu N, Bayramoglu Z. Delayed diagnosis of an intraorbital wooden foreign body. *Orbit* 2018;37(6):468-471.
- 43 Natung T, Shullai W, Lynser D, Tripathy T. A challenging case of a large intraorbital foreign body perforating the nasal septum in a child. *Indian J Ophthalmol* 2018;66(10):1511-1513.
- 44 Singh A, Vathulya M, Mittal SK, Agrawal A, Kumar B, Puthalath AS. Chronic discharging sinus of upper lid due to the missed wooden

foreign body. Nepal J Ophthalmol 2018;10(20):176-179.

- 45 Fernández-Montalvo L, Ibáñez-Flores N, Bruzual-Lezama C, Mendoza-García C, Cuadrado-Claramonte V. Myositis following hidden intraorbital plant foreign body: a case report. *J Fr Ophtalmol* 2019;42(2):e69-e71.
- 46 Chehade LK, Curragh D, Selva D. Traumatic intraorbital wooden foreign body: lessons learnt. *Clin Exp Ophthalmol* 2019;47(4): 543-545.
- 47 Scofield-Kaplan SM, Weidman EK, Moonis G, Dagi Glass LR. Orbital wooden foreign body manifesting as hyperdensity on computed tomography. JAAPOS 2019;23(1):45-47.
- 48 Del Verme J, Giordan E, Marton E, Zanata R, Di Paola F, Canova G, Longatti P. Classification of orbitocranial wooden foreign body penetration injuries: what to do when they violate the intracranial space? A systematic review. *J Neurosurg Sci* 2020;64(2):190-199.
- 49 Jabang JN, Dampha L, Sanyang, Roberts CA, Ceesay B. Management of a large intraorbital wooden foreign body: case report. *Surg Neurol Int* 2020;11:158.
- 50 Wu H, Wang JY, Zhong XC, Shi X, Wu YH, Ye J. Ocular injury resulting in eye removal at a large tertiary care center in China. *Int J Ophthalmol* 2020;13(8):1312-1317.
- 51 Li J, Zhou LP, Jin J, Yuan HF. Clinical diagnosis and treatment of intraorbital wooden foreign bodies. *Zhonghua Chuang Shang Za Zhi* 2016;19(6):322-325.
- 52 Liu D. Common denominators in retained orbital wooden foreign body. Ophthalmic Plast Reconstr Surg 2010;26(6):454-458.
- 53 Taş S, Top H. Intraorbital wooden foreign body: clinical analysis of 32 cases, a 10-year experience. *Turkish J Trauma Emerg Surg: TJTES* 2014;20(1):51-55.
- 54 Tabatabaei SA, Soleimani M, Naderan M, Ahmadraji A, Rajabi MB, Jafari H, Safizade M. A survey of incidental ocular trauma by pencil and pen. *Int J Ophthalmol* 2018;11(10):1668-1673.
- 55 Mercado LNS, Hayre CM. The detection of wooden foreign bodies: an experimental study comparing direct digital radiography (DDR) and ultrasonography. *Radiography (Lond)* 2018;24(4):340-344.
- 56 Glatt HJ, Custer PL, Barrett L, Sartor K. Magnetic resonance imaging and computed tomography in a model of wooden foreign bodies in the orbit. *Ophthalmic Plast Reconstr Surg* 1990;6(2):108-114.