• Brief Report •

Axial length shortening in myopic children with Stickler syndrome after repeated low-level red-light therapy

Xiang-Hua Tang¹, Meng-Ting Yu¹, Yin Hu¹, Ming-Guang He^{1,2,3}, Xiao Yang¹

¹State Key Laboratory of Ophthalmology, Zhongshan Ophthalmic Center, Sun Yat-sen University, Guangdong Provincial Key Laboratory of Ophthalmology and Visual Science, Guangdong Provincial Clinical Research Center for Ocular Diseases, Guangzhou 510060, Guangdong Province, China

²Centre for Eye Research Australia, Royal Victorian Eye and Ear Hospital, Melbourne, Victoria 3004, Australia

³Ophthalmology, Department of Surgery, University of Melbourne, Melbourne, Victoria 3004, Australia

Co-first authors: Xiang-Hua Tang and Meng-Ting Yu

Correspondence to: Xiao Yang. State Key Laboratory of Ophthalmology, Zhongshan Ophthalmic Center, Sun Yat-Sen University, 54 S Xianlie Rd, Guangzhou 510060, Guangdong Province, China. yangx_zoc@163.com

Received: 2023-02-12 Accepted: 2023-08-04

Abstract

• **AIM:** To report the myopia-controlling effect of repeated low-level red-light (RLRL) therapy in patients with Stickler syndrome (STL), an inherited collagenic disease typically presenting with early onset myopia.

• **METHODS:** Three STL children, aged 3, 7, and 11y, received RLRL therapy throughout the follow-up period of 17, 3, and 6mo, respectively after exclusion of fundus anomalies. Data on best-corrected visual acuity (BCVA), intraocular pressure, cycloplegic subjective refraction, ocular biometrics, scanning laser ophthalmoscope, optical coherence tomography, genetic testing, systemic disease history, and family history were recorded.

• **RESULTS:** At the initiation of the RLRL therapy, the spherical equivalent (SE) of 6 eyes from 3 patients ranged from -3.75 to -20.38 D, axial length (AL) were from 23.88 to 30.68 mm, and BCVA were from 0.4 to 1.0 (decimal notation). Myopia progression of all six eyes slowed down after RLRL therapy. AL in five out of the six eyes shortened -0.07 to -0.63 mm. No side effects were observed.

• **CONCLUSION:** Three cases of STL whose progression of myopic shift and AL elongation are successfully reduced and even reversed after RLRL therapy.

• **KEYWORDS:** Stickler syndrome; axial length shortening; myopia; repeated low-level red-light therapy **DOI:10.18240/ijo.2023.10.22**

Citation: Tang XH, Yu MT, Hu Y, He MG, Yang X. Axial length shortening in myopic children with Stickler syndrome after repeated low-level red-light therapy. *Int J Ophthalmol* 2023;16(10):1712-1717

INTRODUCTION

S tickler syndrome (STL), also called hereditary progressive arthro-ophthalmopathy, is a progressive connective tissue disorder induced by mutations in the collagen genes. This disease was first reported by Gunnar Stickler in 1965 and the clinical features include ocular abnormalities, craniofacial defects, hearing loss, and Skeletal disorder^[1]. The ocular abnormalities include myopia, abnormalities of the vitreous, retinal detachment, glaucoma, cataracts, and may even cause blindness^[2].

STL was initially considered as a monogenic disorder. Mutations in various collagen genes were reported^[3], including COL2A1, COL11A1, COL11A2^[4], COL9A1^[5], COL9A2^[6], and COL9A3^[7], which can cause Stickler syndrome type I (STL1) to Stickler syndrome type VI (STL6), respectively^[7]. Studies of the mechanism in STL suggest the mutations of collagen genes affect collagen production and lead to abnormalities in tissues and organs that contain corresponding collagens.

Currently, no standard diagnosis criteria for STL have been established. The diagnostic criteria on STL1 suggested by Rose *et al*^[8] in 2005 has been generally used in all subgroups of STL studies but it has not been validated on large scales. To distinguish atypical STL and improve the rate of STL diagnosis and early treatment^[9], Zhou *et al*^[10] proposed new criteria for STL diagnosis in 2018, adding early-onset high myopia, posterior vitreous detachment/foveal hypoplasia, and hypermobility of the elbow joint as sore points to the diagnostic criteria.

Treatments for SLT mainly focus on prophylaxis and symptomatic management of its associated abnormalities. Regarding myopia in STL, it is reported that more than 80% of the patients showed moderate to severe myopia^[11], and over

Case	SE (D)					AL (mm)				
	Initial visit	Visit prescribing RLRL	Last visit	Change 1 ^a	Change 2 ^b	Initial visit	Visit prescribing RLRL	Last visit	Change 1 ^a	Change 2 ^b
Case 1										
Right	-10.63	-12.25	-10.50	-1.63	1.75	24.79	25.87	25.44	1.08	-0.43
Left	-9.38	-11.00	-9.00	-1.63	2.00	24.46	25.41	24.78	0.95	-0.63
Case 2										
Right	-2.25	-3.75	-3.75	-1.50	0	23.24	23.96	23.89	0.72	-0.07
Left	-2.13	-3.75	-3.75	-1.63	0	23.12	23.88	23.85	0.76	-0.03
Case 3										
Right	-20.38	-20.38	-19.38	0	1.00	30.65	30.68	30.54	0.03	-0.14
Left	-17.75	-17.75	-16.75	0	1.00	30.16	30.28	29.87	0.12	-0.41

^aThe change before RLRL therapy; ^bThe change after RLRL therapy. SE: Spherical equivalent; RLRL: Repeated low-level red light; AL: Axial length.

80% of patients with mutations in COL2A1 or COL11A1 suffered from early-onset high myopia^[10]. Furthermore, it was suggested that myopia is a risk factor for retinal detachment in STL. However, few studies focused on myopia control in STL patients^[11]. The suitable treatment for myopia control in STL remains a mystery.

Repeated low-level red-light (RLRL) therapy is one of the new treatments for myopia control. Animal experiments have proved the efficiency of red light for myopia control in tree shrews^[12-13] and rhesus monkeys^[14] and proved the safety of RLRL in chicken^[15]. A prospective, multicenter, randomized clinical trial^[16-17] has proved the efficacy and safety of RLRL therapy in myopia control in children. It remained unclear whether RLRL therapy could also retard axial elongation in myopic children with STL.

In this research, we described 3 patients with STL who underwent RLRL therapy, whose progression of myopic shift and ocular axial length (AL) elongation was successfully reduced and even reversed after RLRL therapy without side effects.

SUBJECTS AND METHODS

Ethical Approval Ethical approval was obtained from the institutional review board of the Zhongshan Ophthalmic Center (No.2020KYPJ107). Written informed consents were provided by their guardians.

Three STL patients having high myopia or progressive myopia were investigated. The patients were comprehensively diagnosed with STL using 2 criteria reported in 2005^[8] and 2018^[10]. Collagen mutations detected using targeted exon resequencing were confirmed in all these patients.

They received RLRL therapy throughout the follow-up period of 17, 3, and 6mo, respectively. The RLRL therapy was provided by a desktop light therapy device (Eyerising, Suzhou Xuanjia Optoelectronics Technology, Jiangsu Province, China), which is certified as a class IIa device by the China National Medical Products Administration (Register No.17080801039). The device delivers steady 650±10 nm red light with a light power of 0.29 mW through a 4 mm pupil into the user's eye. STL patients completed treatment twice a day with an interval of at least four hours, with each treatment lasting 3min at home, under the supervision of their parents. The treatment was automatically recorded and sent to the trial manager. The treatment compliance was calculated as previously reported^[16]. Evaluations were performed before RLRL was prescribed and at each follow-up visit, without cessation of the therapy. These included slit lamp examination, best-corrected visual acuity (BCVA) in decimal notation, intraocular pressure by non-contact applanation tonometry, cycloplegic subjective refraction, AL measurement (IOLMaster®700, Carl Zeiss Meditec AG, Jena, Germany), scanning laser ophthalmoscope (SLO, Daytona[®], Optos, United Kingdom), and optical coherence tomography (OCT, VG200D, SVision Imaging, Ltd., China). Data on systemic disease history and family history were also collected.

RESULTS

Three STL patients (2 boys and 1 girl; ages ranged from 3 to 11y) were involved in this study. Spherical equivalent (SE) and AL before (change 1) and after (change 2) RLRL treatment are shown in Table 1 and Figure 1. Cases 1–3 were observed 10, 10, and 2mo respectively before RLRL therapy and were followed up for 17, 3, and 6mo respectively after initiation of RLRL therapy. No significant change of abnormalities was found using SLO and OCT and no side effects were observed in all patients during follow-up periods.

Case 1 A 3-year-old boy was referred to the Zhongshan Ophthalmic Center with progressive binocular high myopia. He was diagnosed as STL1 based on the clinical features and gene test results. Ten months after the prescription of single-vision spectacle lenses, his myopic SE and AL increased in both eyes. His BCVA in both eyes was 0.4 which didn't reach the lower limit of normal children^[18]. Though with rapid myopia progression, he was too young to receive orthokeratology (OK)

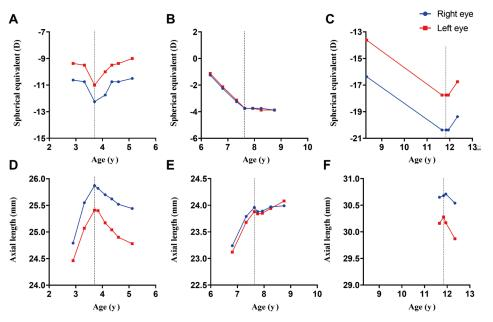

Figure 1 Time course of cycloplegic spherical equivalent refraction and ocular AL Cycloplegic SE refraction of 3 STL patients (Cases 1–3) were shown in A–C, and AL were shown in D–F, respectively. The dotted line showed the time when patients began repeated low-level red-light therapy. STL: Stickler syndrome; SE: Spherical equivalent; AL: Axial length.

lens treatment. Therefore, we prescribed him RLRL therapy after excluding fundus abnormalities through SLO and OCT.

After RLRL therapy for 17mo, his myopic refractive error decreased and AL shortened in both eyes. Choroidal thickness increased by 24.45 and 39.19 μ m in the right and left eyes, respectively. The BCVA of both eyes increased from 0.4 to 0.7. During the observation period, the corneal curvature in the right eye changed from 44.26 to 44.00 D and in the left eye from 44.14 to 44.54 D, while the anterior chamber depth in the right eye decreased from 3.56 to 3.51 mm and in the left eye from 3.52 to 3.48 mm.

Case 2 A 7-year-old boy had been diagnosed as STL1 with progressive binocular moderate myopia. His myopia progressed 6mo after the initial visit when single vision spectacle lenses were prescribed (myopic SE increased by 1.00 D in both eyes and AL increased by 0.55 mm in the right eye and 0.56 mm in the left eye). Defocus incorporate multiple segments spectacle lenses were then prescribed, but his myopia continued to progress in the following 4mo (myopic SE increasing by -0.50 D in the right eye and -0.63 D in the left eye; AL increased by 0.17 mm in the right eye and 0.20 mm in the left eye respectively). Therefore, we prescribed RLRL therapy to him.

After RLRL treatment for 3mo, his progression of myopic shift and AL elongation were successfully reduced. Choroidal thickness increased by 34 μ m in the right eye and 26 μ m in the left. His BCVA in both eyes remained at 1.0 during the follow-up period. The corneal curvature in the right eye changed from 45.04 to 45.11 D and in the left eye from 45.25 to 45.29 D during the observation period.

Case 3 An 11-year-old girl with binocular high myopia and long AL had been diagnosed with Stickler syndrome type II (STL2). The myopic SE in the right increased from 16.38 to 20.38 D and that in the left eye increased from 13.63 to 17.75 D since she was 8 years old, according to the medical records. AL in her left eye continued to increase during the following 2mo. Regarding the high myopia and axial elongation in the left eye, RLRL therapy was prescribed.

After RLRL treatment for 6mo, the AL of both eyes shortened. Choroidal thickness decreased by 11.00 μ m in the right eye and increased by 11.00 μ m in the left eye respectively. The BCVA of her right eye remained 0.7 and that of her left eye increased from 0.7 to 1.0. The corneal curvature in the right eye altered from 43.85 to 43.89 D and in the left eye from 43.92 to 44.37 D, whereas the anterior chamber depth in the right eye fell from 3.79 to 3.77 mm and in the left eye from 3.78 to 3.73 mm over the observation period.

DISCUSSION

In this research, we reported encouraging clinical outcomes of 3 cases of STL with progressive myopia after using RLRL therapy. They all demonstrated reduced progression of myopic shift and AL elongation without side effects, and at least two of them showed myopia reversion, axial shortening, and choroid thickening.

Regarding myopia secondary to STL, previous studies indicated over 80% of patients with mutations in COL2A1 or COL11A1 suffered from early-onset high myopia^[10]. Some studies suggested the myopia of STL is generally congenital and non-progressive^[2,19-20] but some also described STL patients suffering from progressive myopia^[21-22].

Furthermore, Boysen *et al*^[11] analyzed 37 articles with 2324 STL patients and suggested that myopia is a risk factor for retinal detachment. However, most studies just simply reported the myopia prevalence^[10-11] of STL without describing the refraction development of STL. Therefore, more attention should be taken to myopia control in this population.

Current strategies for myopia control includes more time outdoors, OK lens, multisegment spectacle lenses, multifocal design contact lenses, and low-dose atropine. However, limited approaches for myopia control are available for patients with STLs due to their young age, high diopter, and low vision. All the current refractive strategies for myopia control, including OK lens, multisegment spectacle lenses, and multifocal design contact lenses, are based on the peripheral defocus theory. These have a risk of hindering visual development for children who are undergoing the visual experience-dependent critical period of vision. For the OK lens, the total higher order aberration, increases after wearing the OK lens^[23] which reduces retinal image quality^[24]. For low-dose atropine, besides the side effects of reducing the amplitude of accommodation and slight mydriasis^[25], it dilates the pupil^[26] and increases higher order aberration^[27] and reduction of visual quality. In this research, RLRL therapy, an emerging method to inhibit myopia progression, was adopted for myopia control in patients with STLs in this study.

It is generally thought that myopia is an irreversible disease. However, in this research, we described 3 cases of STL with AL shortening and myopia reversed after RLRL therapy. The AL of 5 eyes from 3 cases shortened by over 0.05 mm after RLRL therapy, exceeding the measurement error of optical low-coherence interferometry^[28]. We also measured choroid thickness of the subjects. The values of AL shortening of 5 eyes were 0.43, 0.63, 0.07, 0.14, and 0.41 mm while the corresponding values of choroid thickening were 24.45, 39.19, 34.00, -11.00, 11.00 μ m. The shortening of AL could not be completely explained by the thickening of choroid. The changes of corneal curvature were -0.26, 0.40, 0.07, 0.04, and 0.45 D, which could not completely explain the reversion of refraction.

Clinical trials about the effect of RLRL therapy on normal children also reported the phenomenon of AL shortening. A multicenter randomized controlled trial in 2021 found 70.1% of myopic children achieved AL shortening over 0.05 mm after RLRL therapy at 1-month follow-up^[16] and later they found nearly a quarter of children had AL shortening after 12mo and the averaged shortening is -0.156 mm in RLRL group^[29-30]. Two other studies similarly found the AL of myopic children decreased by about 0.06 mm after 6-month or 9-month RLRL therapy respectively^[31-32]. AL shortening of all these three trials couldn't be completely explained by the thickening of choroid.

In our study, we found a similar phenomenon of AL shortening in children with STL after RLRL therapy compared with normal children in previous studies.

AL shortening has also been reported in a handful of studies of other myopia control strategies. An OK-lens study found shortening of AL in the early phase due to the OK-induced central corneal thinning^[33-34]. As for atropine, ATOM1 found that high-dose (1%) atropine shortened the AL by about -0.14 mm in the first year. Since high-dose atropine led to cycloplegia and photophobia, it was seldom used^[35-36]. Two classic low-dose atropine studies (ATOM2, LAMP)^[37-38] had not found the shortening of AL in the 0.01% dose atropine group. The AL shortening has been found neither in multisegment spectacle lenses^[39] nor in multifocal design contact lenses^[40].

The mechanism of refraction regress and AL shortening is not clear. In this study, thickened choroid and changes in corneal curvature could not fully explain the changes. Scleral collagen remodeling would potentially explain the change but needs future verification.

The reason why BCVA increased in Cases 1 and 3 is not clear, which age effect might partly explain so do RLRL therapy. Red light flicker has been used to treat amblyopia since the 20th century, and it has been shown to improve the vision of half of the patients with amblyopia by 0.2 logMAR^[41-42], though, its underlying mechanisms were still unexplained. Therefore, the improvement of BCVA in this study might benefit from age effect as well as the RLRL therapy. It is necessary to conduct further research to better understand the relationship between them.

The present study is limited by the lack of long-term followup, although some studies have assessed the two-year efficacy and safety of RLRL therapy for myopia control in children^[17] without ocular conditions other than refractive errors. The current short-term study provides preliminary baseline data for further studies. Besides, due to the limited sample size, the 3 cases mentioned in this study might not completely represent all myopic children with STL.

In this research, 3 patients with STL underwent RLRL therapy and reduced myopic shift and AL elongation successfully without side effects observed during the follow-up period, and even some of whom showed AL shortening and refractive reversion.

ACKNOWLEDGEMENTS

Conflicts of Interest: Tang XH, None; **Yu MT,** None; **Hu Y,** None; **He MG** is inventor for the RLRL technology mentioned in the study patented as "A method to increase retinal blood flow and metabolism" (CN201910490186.6) and director in Eyerising Ltd. and Eyerising International Pty Ltd.; **Yang X,** None.

REFERENCES

- 1 Couchouron T, Masson C. Early-onset progressive osteoarthritis with hereditary progressive ophtalmopathy or Stickler syndrome. *Joint Bone Spine* 2011;78(1):45-49.
- 2 Stickler GB, Hughes W, Houchin P. Clinical features of hereditary progressive arthro-ophthalmopathy (Stickler syndrome): a survey. *Genet Med* 2001;3(3):192-196.
- 3 Snead MP, McNinch AM, Poulson AV, Bearcroft P, Silverman B, Gomersall P, Parfect V, Richards AJ. Stickler syndrome, ocular-only variants and a key diagnostic role for the ophthalmologist. *Eye (Lond)* 2011;25(11):1389-400.
- 4 Sirko-Osadsa DA, Murray MA, Scott JA, Lavery MA, Warman ML, Robin NH. Stickler syndrome without eye involvement is caused by mutations in COL11A2, the gene encoding the alpha2(XI) chain of type XI collagen. *J Pediatr* 1998;132(2):368-371.
- 5 Van Camp G, Snoeckx RL, Hilgert N, *et al.* A new autosomal recessive form of Stickler syndrome is caused by a mutation in the COL9A1 gene. *Am J Hum Genet* 2006;79(3):449-457.
- 6 Baker S, Booth C, Fillman C, Shapiro M, Blair MP, Hyland JC, Ala-Kokko L. A loss of function mutation in the COL9A2 gene causes autosomal recessive Stickler syndrome. *Am J Med Genet A* 2011;155A(7):1668-1672.
- 7 Boothe M, Morris R, Robin N. Stickler syndrome: a review of clinical manifestations and the genetics evaluation. J Pers Med 2020;10(3):105.
- 8 Rose PS, Levy HP, Liberfarb RM, Davis J, Szymko-Bennett Y, Rubin BI, Tsilou E, Griffith AJ, Francomano CA. Stickler syndrome: clinical characteristics and diagnostic criteria. *Am J Med Genet* 2005;138A(3):199-207.
- 9 Snead MP, Richards AJ, McNinch AM, *et al.* Stickler syndrome–lessons from a national cohort. *Eye (Lond)* 2021:1-7.
- 10 Zhou L, Xiao XS, Li SQ, Jia XY, Wang PF, Sun WM, Zhang FS, Li JZ, Li T, Zhang QJ. Phenotypic characterization of patients with early-onset high myopia due to mutations in *COL2A1* or *COL11A1*: why not Stickler syndrome? *Mol Vis* 2018;24:560-573.
- 11 Boysen KB, La Cour M, Kessel L. Ocular complications and prophylactic strategies in Stickler syndrome: a systematic literature review. *Ophthalmic Genet* 2020;41(3):223-234.
- 12 Gawne TJ, Ward AH, Norton TT. Long-wavelength (red) light produces hyperopia in juvenile and adolescent tree shrews. *Vision Res* 2017;140:55-65.
- 13 Gawne TJ, Siegwart JT Jr, Ward AH, Norton TT. The wavelength composition and temporal modulation of ambient lighting strongly affect refractive development in young tree shrews. *Exp Eye Res* 2017;155:75-84.
- 14 Hung LF, Arumugam B, She Z, Ostrin L, Smith EL 3rd. Narrow-band, long-wavelength lighting promotes hyperopia and retards visioninduced myopia in infant rhesus monkeys. *Exp Eye Res* 2018;176: 147-160.
- 15 Wang YP, Liang ZY, Chen S, Yang WC, Kong JH. Chronic photodamage in the chicken retina using 650-nm semiconductor laser.

Int J Ophthalmol 2019;12(6):936-942.

- 16 Jiang Y, Zhu ZT, Tan XP, *et al.* Effect of repeated low-level red-light therapy for myopia control in children: a multicenter randomized controlled trial. *Ophthalmology* 2022;129(5):509-519.
- 17 Xiong RL, Zhu ZT, Jiang Y, Kong XB, Zhang J, Wang W, Kiburg K, Yuan YX, Chen YP, Zhang SR, Xuan M, Zeng JW, Morgan IG, He MG. Sustained and rebound effect of repeated low-level red-light therapy on myopia control: a 2-year post-trial follow-up study. *Clin Exp Ophthalmol* 2022;50(9):1013-1024.
- 18 Chinese Association for Pediatric Ophthalmology and Strabismus; Pediatric Ophthalmology and Strabismus Group of Chinese Ophthalmologist Association. Expert consensus on prevention and treatment of amblyopia in children. *Chinese Journal of Ophthalmology* 2021;57(05):336-40.
- 19 Snead MP, Yates JR. Clinical and molecular genetics of Stickler syndrome. J Med Genet 1999;36(5):353-359.
- 20 Poulson AV, Hooymans JM, Richards AJ, Bearcroft P, Murthy R, Baguley DM, Scott JD, Snead MP. Clinical features of type 2 Stickler syndrome. *J Med Genet* 2004;41(8):e107.
- 21 Popkin JS, Polomeno RC. Stickler's syndrome (hereditary progressive arthro-ophthalmopathy). *Can Med Assoc J* 1974;111(10):1071-1076.
- 22 Spallone A. Stickler's syndrome: a study of 12 families. *Br J Ophthalmol* 1987;71(7):504-509.
- 23 Yin YW, Zhao Y, Wu XY, Jiang MY, Xia XB, Chen Y, Song WT, Hu SF, Zhou X, Young K, Wen D. One-year effect of wearing orthokeratology lenses on the visual quality of juvenile myopia: a retrospective study. *PeerJ* 2019;7:e6998.
- 24 Hughes RP, Vincent SJ, Read SA, Collins MJ. Higher order aberrations, refractive error development and myopia control: a review. *Clin Exp Optom* 2020;103(1):68-85.
- 25 Jonas JB, Ang M, Cho P, et al. IMI prevention of myopia and its progression. *Invest Ophthalmol Vis Sci* 2021;62(5):6.
- 26 Chia A, Chua WH, Cheung YB, Wong WL, Lingham A, Fong A, Tan D. Atropine for the treatment of childhood myopia: safety and efficacy of 0.5%, 0.1%, and 0.01% doses (Atropine for the Treatment of Myopia 2). *Ophthalmology* 2012;119(2):347-354.
- 27 Salmon TO, van de Pol C. Normal-eye Zernike coefficients and root-mean-square wavefront errors. J Cataract Refract Surg 2006;32(12):2064-2074.
- 28 Carkeet A, Saw SM, Gazzard G, Tang W, Tan DT. Repeatability of IOLMaster biometry in children. *Optom Vis Sci* 2004;81(11):829-834.
- 29 Wang W, Jiang Y, Zhu ZT, *et al.* Axial shortening in myopic children after repeated low-level red-light therapy: post hoc analysis of a randomized trial. *Ophthalmol Ther* 2023;12(2):1223-1237.
- 30 Wang W, Jiang Y, Zhu ZT, et al. Clinically significant axial shortening in myopic children after repeated low-level red light therapy: a retrospective multicenter analysis. Ophthalmol Ther 2023;12(2):999-1011.
- 31 Xiong F, Mao T, Liao HF, *et al.* Orthokeratology and low-intensity laser therapy for slowing the progression of myopia in children. *Biomed Res Int* 2021;2021:8915867.

- 32 Zhou L, Xing C, Qiang W, Hua CQ, Tong LY. Low-intensity, longwavelength red light slows the progression of myopia in children: an Eastern China-based cohort. *Ophthalmic Physiol Opt* 2022;42(2): 335-344.
- 33 Swarbrick HA, Alharbi A, Watt K, Lum E, Kang P. Myopia control during orthokeratology lens wear in children using a novel study design. *Ophthalmology* 2015;122(3):620-630.
- 34 Vincent SJ, Cho P, Chan KY, et al. CLEAR–Orthokeratology. Cont Lens Anterior Eye 2021;44(2):240-269.
- 35 Chua WH, Balakrishnan V, Chan YH, Tong L, Ling Y, Quah BL, Tan D. Atropine for the treatment of childhood myopia. *Ophthalmology* 2006;113(12):2285-2291.
- 36 Saw SM, Matsumura S, Hoang QV. Prevention and management of myopia and myopic pathology. *Invest Ophthalmol Vis Sci* 2019;60(2):488-499.
- 37 Chia A, Lu QS, Tan D. Five-year clinical trial on atropine for the treatment of myopia 2: myopia control with atropine 0.01% eyedrops. *Ophthalmology* 2016;123(2):391-399.

- 38 Yam JC, Jiang YN, Tang SM, et al. Low-concentration atropine for myopia progression (LAMP) study: a randomized, double-blinded, placebo-controlled trial of 0.05%, 0.025%, and 0.01% atropine eye drops in myopia control. *Ophthalmology* 2019;126(1):113-124.
- 39 Lam CS, Tang WC, Lee PH, Zhang HY, Qi H, Hasegawa K, To CH. Myopia control effect of defocus incorporated multiple segments (DIMS) spectacle lens in Chinese children: results of a 3-year followup study. *Br J Ophthalmol* 2022;106(8):1110-1114.
- 40 Ruiz-Pomeda A, Pérez-Sánchez B, Valls I, Prieto-Garrido FL, Gutiérrez-Ortega R, Villa-Collar C. MiSight Assessment Study Spain (MASS). A 2-year randomized clinical trial. *Graefes Arch Clin Exp Ophthalmol* 2018;256(5):1011-1021.
- 41 Parrozzani A, Fedriga P, Ferrari E, De Vincentiis L. A new hypothesis for the treatment of amblyopia: the flicker stimulator. *J Fr Ophtalmol* 1984;7(3):233-236.
- 42 Zhang ZP, Yang SM, Jiang CP, Li SH. Clinical observation on treatment of amblyopia with red light flicker. *Yan Ke Xue Bao* 1988;4(4):232-237.